

# Bimonthly half-dose ranibizumab in large pigment epithelial detachment and retinal angiomatous proliferation with high risk of retinal pigment epithelium tear: a case report

Jordi Monés<sup>1,2</sup>

Marc Biarnés<sup>1</sup>

Josep Badal<sup>1</sup>

<sup>1</sup>Institut de la Màcula i de la Retina, Barcelona, Spain; <sup>2</sup>Barcelona Macula Foundation, Barcelona, Spain

**Introduction:** The management of large pigment epithelial detachments (PEDs) associated with retinal angiomatous proliferation (RAP) remains a challenge due to the high risk of retinal pigment epithelial (RPE) tear. We describe the successful progressive anatomical result and the maintenance of visual acuity to bimonthly, half-dose ranibizumab in a patient with this condition.

**Purpose:** To describe the management of a large PED secondary to RAP with bimonthly, half-dose ranibizumab.

**Method:** Case report.

**Patient:** A 71-year-old woman presented with visual symptoms due to an enlarged PED, compared with previous visits, secondary to a RAP lesion, with a visual acuity of 20/32. To reduce the risk of an RPE tear and a significant decrease in vision, we discussed with the patient the possibility of treating the lesion in a progressive manner, with more frequent but smaller doses of ranibizumab. The patient was treated biweekly with 0.25 mg of ranibizumab until flattening of the PED.

**Results:** The large PED flattened progressively, and visual acuity was preserved with no adverse events.

**Discussion:** The use of half-dose antiangiogenic therapy may be useful in managing large vascularized PED associated with RAP, in an attempt to reduce the risk of RPE tear.

**Keywords:** age-related macular degeneration, pigment epithelial detachment, ranibizumab, retinal angiomatous proliferation, RPE tear

## Introduction

Retinal pigment epithelial (RPE) tear is a major concern in the management of large pigment epithelial detachments (PEDs) secondary to exudative age-related macular degeneration. Although large PEDs can be associated with occult choroidal neovascularization (CNV), they also frequently occur with retinal angiomatous proliferation (RAP) lesions,<sup>1</sup> a special form of wet age-related macular degeneration that accounts for approximately 10%–15% of the cases of the disease.<sup>2</sup>

There are a number of treatments that are not effective in RAP lesions, including photodynamic therapy with or without steroids. Fortunately, these lesions have had a better prognosis since the advent of anti-vascular endothelial growth factor (VEGF) therapy, although there is a need for continuous treatment due to the recurring nature of these lesions.<sup>3,4</sup> Unfortunately, as with other therapies, there is a high incidence of

Correspondence: Jordi Monés  
Institut de la Màcula i de la Retina,  
c/Vilana 12, office 90 (Centro Médico  
Teknon), Barcelona 08022, Spain  
Tel +34 935 950 155  
Fax +34 935 950 345  
Email jmones@institutmacularetina.com

RPE tears after antiangiogenic treatment of vascularized PED in RAP lesions (reaching 36.8% in a recent series),<sup>5</sup> with most patients becoming legally blind.<sup>1</sup> The high incidence rate of RPE tears after initiating anti-VEGF therapy<sup>6,7</sup> suggests that, at least in some cases, RPE tears can be induced by the treatment.

The size of the PED has been reported as the single most important predictor of RPE tear after treatment with intravitreal anti-VEGF.<sup>6,8</sup> It has been proposed that RPE tears may occur due to stretching forces on a weakened RPE<sup>9,10</sup> or to retraction of the CNV secondary to anti-VEGF therapy. In this case, using a lower dose might decrease the risk of an RPE tear.

We present the case of a patient with a large PED associated with a RAP lesion. To decrease the risk of an RPE tear, we used half-dose ranibizumab 0.25 mg every 2 weeks until flattening of the PED, followed by regular dosing according to clinical judgment.

## Case report

A 71-year-old Caucasian female with a large, stable, subfoveal serous PED in the right eye (RE) and early age-related macular degeneration with confluent drusen in the left eye (LE) had been monitored since March 2008 (Figure 1A–D). Her baseline best-corrected visual acuity (BCVA) was 20/25 in the RE and 20/20 in the LE. Due to the stability of the lesion and the good BCVA, the patient had been observed for 45 months with no treatment.

In February 2012, the patient noticed metamorphopsia and decreased vision and came for consultation. Her BCVA in the RE dropped to 20/40 and remained basically unchanged in the LE. The PED increased in size and there were intraretinal cystic changes. The findings on spectral domain optical coherence tomography and fluorescein angiography were suggestive of a RAP lesion (Figure 2A–D).

The high risk of an RPE tear and visual loss after intravitreal injection of any anti-VEGF therapy was discussed with the patient. A less aggressive approach was proposed, which involved a decreased dose and a more frequent regimen of ranibizumab in order to lower the biological stress on the PED.

After four biweekly injections of 0.25 mg of ranibizumab, the PED flattened progressively and there were no ocular adverse events, specifically no RPE tears (Figures 3A–D and 4A–D). From then on, the patient was treated monthly due to a lack of complete resolution of intraretinal fluid with

the conventional 0.5 mg dose. At the last visit, on November 2012, metamorphopsia was unnoticeable, BCVA remained at 20/40, and there was a marked anatomic improvement (Figure 5A–D).

## Discussion

The management of large PEDs is controversial due to the wide range of BCVA in these patients and the variable natural course of the condition (stability of the PED over many months, collapse and progression toward RPE atrophy, conversion from serous to vascularized PED, or spontaneous RPE tears have all been described). Additionally, the response to treatment is often unpredictable. Furthermore, the current therapeutic strategies can trigger some adverse events that worsen the functional and anatomical status of the patient, and RPE tears are high in the rank of such complications. Although full-dose ranibizumab given monthly would have achieved the same effect in flattening the retina, the risk of complications such as RPE tear and subsequent visual loss must be taken into account when managing these patients.

To avoid the occurrence of such complications, we managed the patient with a two-step approach:

- First, we decreased the dose of ranibizumab by half but injected it twice as frequently (biweekly). The mechanism of action of this approach may be two-fold. First, a lower volume of intravitreal fluid may decrease the mechanical stress on the RPE by making the flattening smoother and more gradual. Second, a decreased concentration of ranibizumab may have a less intense effect on the contraction of the neovascular tissue, avoiding its acute regression and the tension this may transfer to the outer side of the RPE, where CNV may be adherent. Both mechanisms may be acting simultaneously to achieve the desired effect. The biweekly administration accomplishes the net monthly delivery of 0.5 mg of ranibizumab, according to current guidelines, and should ensure a therapeutic dose in the outer retina.
- Second, we reintroduced the pro re nata strategy with the 0.5 mg dose to address the retinal portion of the lesion once the PED was flattened and the risk of an RPE tear decreased.

In summary, more frequent half dosing of anti-VEGF drugs may retain a therapeutic effect while minimizing the incidence of RPE tears in patients with large vascularized PED. This strategy merits further consideration in the therapeutic armamentarium for this condition.



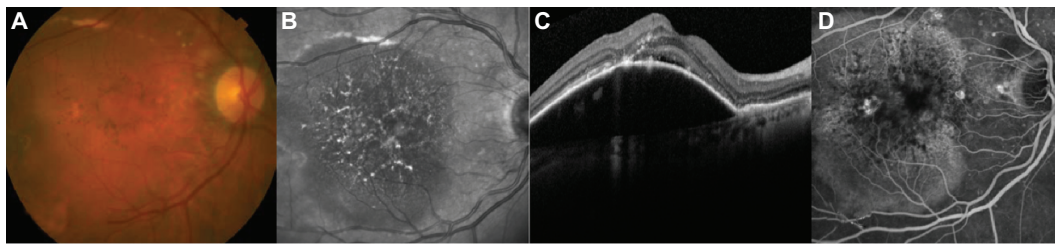

**Figure 1 (A–D)** Fundus photography, infrared imaging, spectral domain optical coherence tomography, and fluorescence angiography 3 months before visual symptoms. There is a subfoveal pigment epithelial detachment with minimal subretinal fluid.



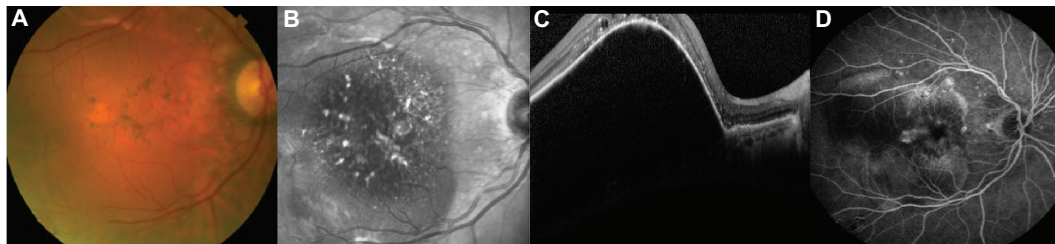

**Figure 2 (A–D)** The patient complained of sudden metamorphopsia and decreased vision. The pigment epithelial detachment has increased and there is cystoid macular edema. These findings are suggestive of a vascularized pigment epithelial detachment caused by retinal angiomatous proliferation.



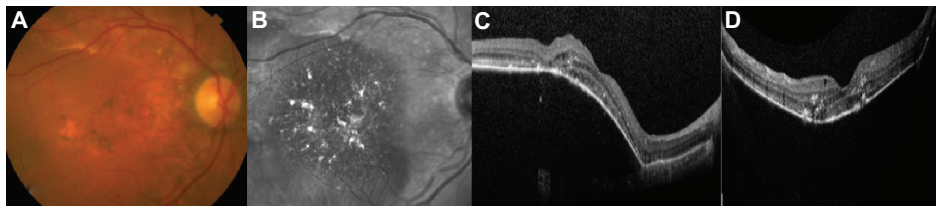

**Figure 3 (A–D)** Fifteen days after the first injection, there is a slight improvement in pigment epithelial detachment height.



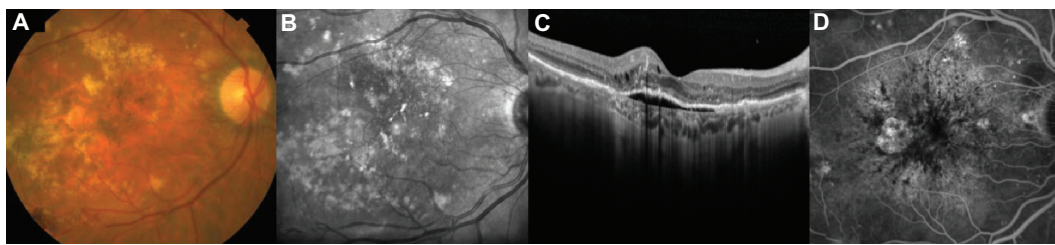

**Figure 4 (A–D)** After four biweekly injections of ranibizumab 0.25 mg, there is a marked improvement in pigment epithelial detachment. Some cystic changes remain, as seen on spectral domain optical coherence tomography, and there are pigmentary changes and lipid deposition in the fundus.



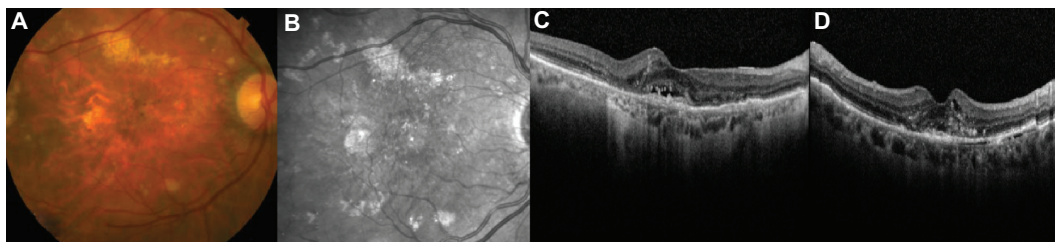

**Figure 5 (A–D)** Eight months later (November 2012), after four biweekly treatments with ranibizumab 0.25 mg and four additional treatments, as needed, with ranibizumab 0.5 mg, the pigment epithelial detachment is resolved, and minimal subretinal and intraretinal fluid remains.

## Disclosure

Financial support: Barcelona Macula Foundation. Financial disclosure: Jordi Monés: consultant/adviser: Novartis, Bayer, Allergan, Ophthotech, Notalvision, Allimera; grant support: Novartis, Bayer, Ophthotech; lecture fees: Novartis, Bayer, Allergan, Ophthotech. Marc Biarnés: lecture fees: Novartis. Josep Badal: none.

## References

1. Gutfleisch M, Heimes B, Schumacher M, Dietzel M, Lommatzsch A, Bird A, et al. Long-term visual outcome of pigment epithelial tears in association with anti-VEGF therapy of pigment epithelial detachment in AMD. *Eye (Lond)*. 2011;25(9):1181–1186.
2. Gross NE, Aizman A, Brucker A, Klancnik JM Jr, Yannuzzi LA. Nature and risk of neovascularization in the fellow eye of patients with unilateral retinal angiomatous proliferation. *Retina*. 2005;25(6):713–718.
3. Meyerle CB, Freund KB, Iturralde D, Spaide RF, Sorenson JA, Slakter JS, et al. Intravitreal bevacizumab (Avastin) for retinal angiomatous proliferation. *Retina*. 2007;27(4):451–457.
4. Ghazi NG, Knappe RM, Kirk TQ, Tiedeman JS, Conway BP. Intravitreal bevacizumab (Avastin) treatment of retinal angiomatous proliferation. *Retina*. 2008;28(5):689–695.
5. Introini U, Torres Gimeno A, Scotti F, Setaccioli M, Giatsidis S, Bandello F. Vascularized retinal pigment epithelial detachment in age-related macular degeneration: treatment and RPE tear incidence. *Graefes Arch Clin Exp Ophthalmol*. 2012;250(9):1283–1292.
6. Chang LK, Sarraf D. Tears of the retinal pigment epithelium: an old problem in a new era. *Retina*. 2007;27(5):523–534.
7. Cunningham ET Jr, Feiner L, Chung C, Tuomi L, Ehrlich JS. Incidence of retinal pigment epithelial tears after intravitreal ranibizumab injection for neovascular age-related macular degeneration. *Ophthalmology*. 2011;118(12):2447–2452.
8. Leitritz M, Gelissen F, Inhoffen W, Voelker M, Ziemssen F. Can the risk of retinal pigment epithelium tears after bevacizumab treatment be predicted? An optical coherence tomography study. *Eye (Lond)*. 2008;22(12):1504–1507.
9. Lafaut BA, Aisenbrey S, Vanden Broecke C, Krott R, Jonescu-Cuypers CP, Reynders S, et al. Clinicopathological correlation of retinal pigment epithelial tears in exudative age related macular degeneration: pretear, tear, and scarred tear. *Br J Ophthalmol*. 2001;85(4):454–460.
10. Pauleikhoff D, Loffert D, Spital G, Radermacher M, Dohrmann J, Lommatzsch A, et al. Pigment epithelial detachment in the elderly. Clinical differentiation, natural course and pathogenetic implications. *Graefes Arch Clin Exp Ophthalmol*. 2002;240(7):533–538.

### Clinical Ophthalmology

Dovepress

### Publish your work in this journal

Clinical Ophthalmology is an international, peer-reviewed journal covering all subspecialties within ophthalmology. Key topics include: Optometry; Visual science; Pharmacology and drug therapy in eye diseases; Basic Sciences; Primary and Secondary eye care; Patient Safety and Quality of Care Improvements. This journal is indexed on

Submit your manuscript here: <http://www.dovepress.com/clinical-ophthalmology-journal>

PubMed Central and CAS, and is the official journal of The Society of Clinical Ophthalmology (SCO). The manuscript management system is completely online and includes a very quick and fair peer-review system, which is all easy to use. Visit <http://www.dovepress.com/testimonials.php> to read real quotes from published authors.