

Successful treatment of neovascular age-related macular degeneration following single bevacizumab failure using aflibercept in a vitrectomized eye

Paul Hahn

Duke Eye Center, Duke University
Medical Center, Durham, NC, USA

Abstract: Intravitreal anti-vascular endothelial growth factor (VEGF) pharmacotherapy in vitrectomized eyes remains a challenge due to the reduced half-life of these agents. Aflibercept may have stronger binding activity and a longer intravitreal half-life compared to bevacizumab and ranibizumab, but its use in postvitrectomy eyes has not been reported. We present a case of an 89-year-old female, with recurrent choroidal neovascularization 10 years following prior macular translocation vitrectomy surgery for neovascular age-related macular degeneration, successfully treated with monthly aflibercept injections initiated following poor response to a single initial bevacizumab injection. This report suggests that aflibercept may be an important treatment option for vitrectomized eyes requiring anti-VEGF treatment.

Keywords: anti-VEGF, vitrectomized, aflibercept, neovascular age-related macular degeneration

Introduction

The treatment of neovascular age-related macular degeneration (NVARMD) and other retinal diseases has been transformed by the development of intravitreal anti-vascular endothelial growth factor (VEGF) pharmacotherapy. These agents effectively stabilize and can even reverse the natural course of vision loss. Reduced efficacy of these agents has been observed in vitrectomized eyes, in which more rapid diffusion and clearance of intravitreal therapies compared to nonvitrectomized eyes poses a challenge in treatment of retinal diseases in eyes having undergone vitrectomy.¹

Aflibercept, the newest of the anti-VEGF agents, may have stronger binding activity with a longer half-life compared to bevacizumab and ranibizumab.² Given these potential pharmacokinetic advantages, aflibercept may be better suited for treatment of retinal diseases in vitrectomized eyes.

Case description

An 89-year-old Caucasian female presented with acute-onset metamorphopsia and vision loss in the left eye. She had a history of NVARMD, with a longstanding, stable disciform scar and finger-counting vision in the right eye and a history of macular translocation surgery (with concurrent cataract extraction and subsequent strabismus surgery and silicone oil removal) 10 years prior in the left eye. Over the ensuing 10 years following macular translocation, she maintained regular follow-up examinations, with stable left-eye vision at the 20/32–20/50 level without active choroidal neovascularization (CNV) or need for subsequent treatment. Three months following an examination recording 20/40 vision and stable findings (10 years following macular

Correspondence: Paul Hahn
Duke Eye Center, DUMC 3802,
Durham, NC 27710, USA
Tel +1 919 684 5631
Fax +1 919 681 6474
Email paul.s.hahn@duke.edu

translocation), she reported awakening with “blurry, dark, and wavy” vision loss in the left eye. On exam, her visual acuity measured 20/100. Her anterior-segment examination including intraocular pressure was unremarkable. Her fundus examination demonstrated geographic atrophy along the inferior arcade, consistent with prior macular translocation surgery, without any ophthalmoscopically visible heme, fluid, or exudates (Figure 1). Fluorescein angiography demonstrated leakage consistent with CNV (Figure 1), and optical coherence tomography (OCT) imaging demonstrated a subretinal CNV lesion without associated fluid (Figure 2). This lesion was not present on OCT imaging at her recent visit 3 months prior.

Given these findings, prompt anti-VEGF treatment to the left eye was recommended, and the patient was treated that day with intravitreal injection of bevacizumab 1.25 mg. She returned 4 weeks later as scheduled reporting worsening of her visual acuity, which had deteriorated to 20/160. Her ophthalmoscopic and imaging findings remained essentially unchanged. Given the absence of appropriate response in a functionally monocular patient, the decision was made to switch treatment to aflibercept 2.0 mg. One month after a single aflibercept injection, her visual acuity dramatically improved to 20/80. An additional aflibercept injection was administered, and her visual acuity further improved 1 month later to 20/50. Ongoing monthly aflibercept injections were administered, with improvement of visual acuity to 20/32 after four consecutive aflibercept injections. OCT imaging was repeated at 3-month intervals after aflibercept initiation, resulting in fibrosis and moderate shrinkage of her CNV.

Discussion

While intravitreal pharmacotherapy has revolutionized the clinical treatment of retinal diseases, management of eyes

following prior vitrectomy has been challenging due to the altered pharmacokinetics of intravitreal agents, which have a shorter half-life and reduced efficacy in the vitrectomized eye. Investigations with a sustained-release dexamethasone intravitreal implant (Ozurdex; Allergan, Irvine, CA, USA) have demonstrated successful treatment of macular edema associated with central retinal vein occlusion, uveitis, and diabetic retinopathy in vitrectomized eyes,³⁻⁵ but novel anti-VEGF treatment options beyond higher or more frequent dosing have not been described. Aflibercept, the newest of the anti-VEGF agents, has stronger binding activity and extended half-life compared to bevacizumab and ranibizumab, and successful treatment of diseases recalcitrant to prior bevacizumab or ranibizumab injections has been reported.⁶ Similarly, this pharmacokinetic profile may be favorable for the treatment of vitrectomized eyes despite the challenges initially identified with bevacizumab and ranibizumab. To the author’s knowledge, there are no reports of intravitreal treatment in vitrectomized eyes using aflibercept described in the literature.

In the case reported herein, a monocular patient with acute loss of vision and new-onset CNV secondary to NVARMD in a vitrectomized eye was poorly responsive with worsening visual acuity after a single injection with bevacizumab, but demonstrated dramatic improvement in visual acuity after a single aflibercept injection, with continued improvement in retinal architecture and return to baseline visual acuity following serial aflibercept injections. It is certainly possible that the favorable response seen in this patient would have occurred with ongoing bevacizumab injections. However, given the stronger binding activity and extended half-life with a similar safety profile, the author advocates consideration of aflibercept for treatment of postvitrectomy eyes. This case represents proof of concept that the theoretical

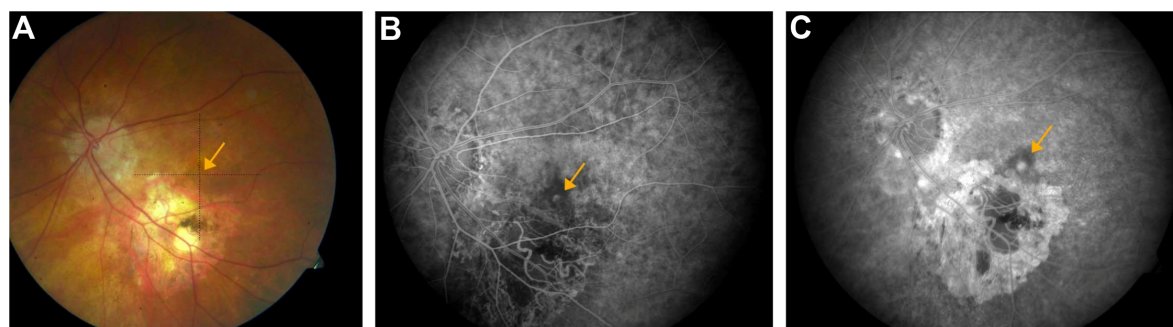

Figure 1 Fundus photograph (A) at presentation demonstrates stable findings following macular translocation for age-related macular degeneration, with geographic atrophy along the inferior arcades and no visible heme, fluid, or exudates. Early (B) and mid-phase (C) fluorescein angiograms at presentation demonstrate a small leaking juxtafoveal choroidal neovascularization lesion (orange arrow). A window defect corresponding to the inferior atrophy is also noted. No ophthalmoscopic evidence for active choroidal neovascularization is visible (orange arrow, A).

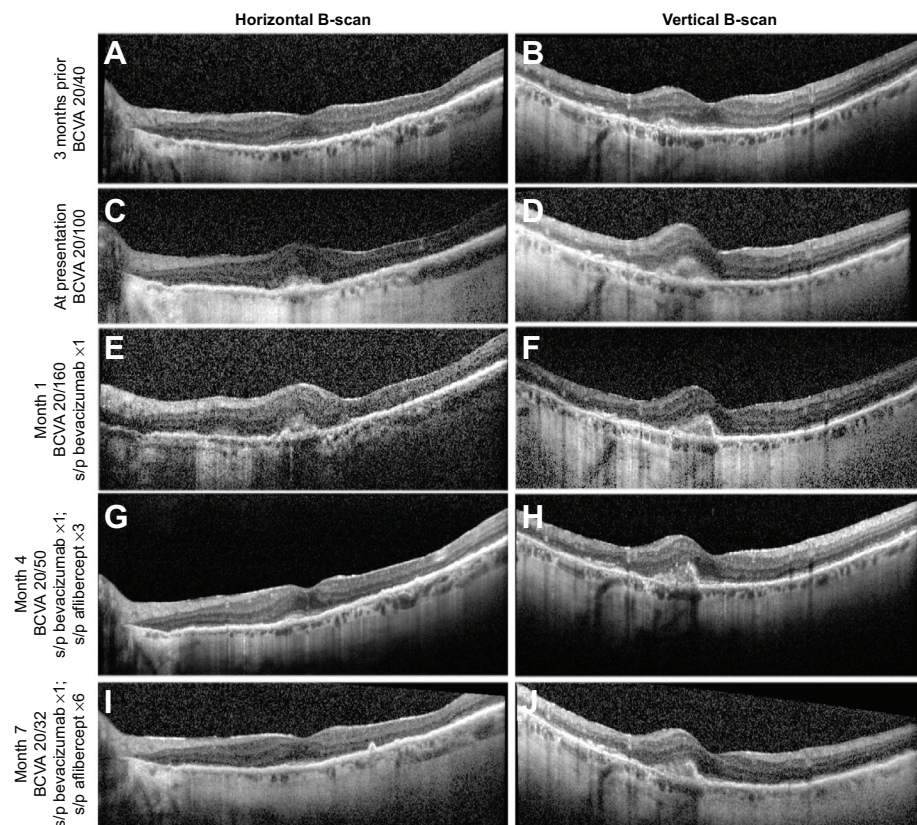

Figure 2 Horizontal (left column) and vertical (right column) individual B-scan images from indicated time points.

Notes: At the patient's stable visit 3 months prior to presentation (**A, B**), her fovea is intact without evidence of neovascularization. At presentation (**C, D**), a new subfoveal choroidal neovascularization lesion is identified. No appreciable change is noted after a single bevacizumab injection (month 1) (**E, F**), but progressive shrinkage of the choroidal neovascularization lesion with visual improvement to baseline is noted at month 4 (**G, H**) and month 7 (**I, J**), following aflibercept treatment.

Abbreviations: BCVA, best-corrected visual acuity; s/p, status post.

pharmacokinetic advantages of aflibercept may allow for successful treatment of vitrectomized eyes, and further studies are warranted to test this hypothesis.

Disclosure

The author reports no conflicts of interest in this work.

References

1. Yanyali A, Aytug B, Horozoglu F, Nohutcu AF. Bevacizumab (Avastin) for diabetic macular edema in previously vitrectomized eyes. *Am J Ophthalmol*. 2007;144(1):124–126.
2. Stewart MW, Rosenfeld PJ, Penha FM, et al. Pharmacokinetic rationale for dosing every 2 weeks versus 4 weeks with intravitreal ranibizumab, bevacizumab, and aflibercept (vascular endothelial growth factor Trap-eye). *Retina*. 2012;32(3):434–457.
3. Boyer DS, Faber D, Gupta S, et al. Dexamethasone intravitreal implant for treatment of diabetic macular edema in vitrectomized patients. *Retina*. 2011;31(5):915–923.
4. Reibaldi M, Russo A, Zagari M, et al. Resolution of persistent cystoid macular edema due to central retinal vein occlusion in a vitrectomized eye following intravitreal implant of dexamethasone 0.7 mg. *Case Rep Ophthalmol*. 2012;3(1):30–34.
5. Adán A, Pelegrín L, Rey A, et al. Dexamethasone intravitreal implant for treatment of uveitic persistent cystoid macular edema in vitrectomized patients. *Retina*. 2013;33(7):1435–1440.
6. Grewal DS, Gill MK, Sarezyk D, Lyon AT, Mirza RG. Visual and anatomical outcomes following intravitreal aflibercept in eyes with recalcitrant neovascular age-related macular degeneration: 12-month results. *Eye (Lond)*. 2014;28(7):895–899.

Clinical Ophthalmology

Publish your work in this journal

Clinical Ophthalmology is an international, peer-reviewed journal covering all subspecialties within ophthalmology. Key topics include: Optometry; Visual science; Pharmacology and drug therapy in eye diseases; Basic Sciences; Primary and Secondary eye care; Patient Safety and Quality of Care Improvements. This journal is indexed on

Submit your manuscript here: <http://www.dovepress.com/clinical-ophthalmology-journal>

Dovepress

PubMed Central and CAS, and is the official journal of The Society of Clinical Ophthalmology (SCO). The manuscript management system is completely online and includes a very quick and fair peer-review system, which is all easy to use. Visit <http://www.dovepress.com/testimonials.php> to read real quotes from published authors.