

Bevacizumab (Avastin[®]) for the management of anterior chamber neovascularization and neovascular glaucoma

Dimitrios Brouzas
Antonios Charakidas
Marilita Moschos
Chryssanthi Koutsandrea
Michael Apostolopoulos
Stefanos Baltatzis

1st Department of Ophthalmology,
University of Athens, Athens, Greece

Purpose: To establish the efficacy and safety of intravitreal bevacizumab in reducing iris and anterior chamber angle neovascularization and managing neovascular glaucoma.

Design: Prospective interventional case series.

Patient and methods: Eleven eyes of 11 patients with iris and anterior chamber angle neovascularization with refractory intraocular pressure were treated with intravitreal injection of 1.25 mg bevacizumab (Avastin[®]). The study group included eight males and three females aged 23 to 77 years (average, 62 years). Out of the 11 cases, five had proliferative diabetic retinopathy, of whom two had undergone vitrectomy for tractional retinal detachment and vitreous hemorrhage, and six were secondary to ischemic central retinal vein occlusion (CRVO). All patients were followed for eight to 16 months (average, 10 months).

Results: Iris and anterior chamber angle neovascularization receded in all eyes after one to three injections at monthly intervals. In five eyes, neovascularization recurred during the follow-up period. The intraocular pressure normalized in one eye. Four eyes were controlled with anti-glaucoma drops. A cyclodestructive procedure was required in two eyes. An Ahmed drainage valve was implanted in four eyes, including one controlled with additional antiglaucoma drops and one in which the intraocular pressure remained high while on maximum antiglaucoma medication and a cyclodestructive procedure was scheduled.

Conclusions: Bevacizumab appears to be effective in reducing iris and anterior chamber angle neovascularization and is likely to extend our therapeutic options in the management of neovascular glaucoma.

Keywords: bevacizumab, Avastin[®], iris neovascularization, anterior chamber angle neovascularization, neovascular glaucoma

Retinal ischemia and vascular endothelial growth factor (VEGF) have been implicated as major angiogenic stimuli responsible for retinal neovascularization. In addition, they are implicated in the growth of abnormal blood vessels on iris, anterior chamber angle, and in the development of neovascular glaucoma.

The standard treatment for iris and anterior angle neovascularization is panretinal photocoagulation (PRP), whereas in cases with intraocular pressure (IOP) rise, therapeutic options include PRP with topical antiglaucoma drops, per os carbonic anhydrase inhibitors, tube drainage procedures, photodynamic therapy,¹ or cyclodestructive procedures.

Bevacizumab (Avastin[®]; Genentech/Roche), a humanized antibody to VEGF, was recently reported to be of benefit in retinal and iris neovascularization due to

Correspondence: Dimitrios Brouzas
10 G. Papadreu str, Byron-Athens
162 31, Greece
Tel +30 210 765 2909
Fax +30 210 765 2909
Email brouzas@yahoo.com

diabetic retinopathy,²⁻⁵ in iris neovascularization due to central retinal vein occlusion (CRVO),^{5,6} central retinal artery occlusion,⁶ and managing IOP in CRVO,⁷ anterior ischemic syndrome,⁸ and neovascular glaucoma of various etiologies.⁹ In addition, intracameral bevacizumab followed by trabeculectomy reportedly results in good surgical outcomes.¹⁰

This case series demonstrates the effectiveness and safety of intravitreal bevacizumab in the management of anterior chamber and iris neovascularization and as an adjunct treatment of neovascular glaucoma of various etiologies.

Patients and methods

Eleven eyes of 11 consecutive patients with iris and anterior chamber angle neovascularization and refractory IOP while on maximum antiglaucoma medication, were treated with intravitreal injections of 0.05 ml (1.25 mg) bevacizumab (Avastin®). Retreatment was based on biomicroscopic evidence of residual iris or anterior chamber neovascularization at monthly intervals until the disappearance of neovascularization.

The study group included eight male and three female patients, aged 23 to 77 years (average, 62 years). Out of the 11 cases, five had proliferative diabetic retinopathy, of whom two had undergone vitrectomy for tractional retinal detachment and vitreous hemorrhage, and six were secondary to ischemic CRVO.

The average IOP on presentation was 40.8 mmHg (standard deviation [SD] = 5.3) while on maximum antiglaucoma medication. Seven patients had undergone prior panretinal laser photocoagulation (PRP), of whom three had additional PRP after bevacizumab injections. One additional patient commenced PRP after bevacizumab treatment, whereas the remaining three patients were not able to undergo any PRP because of dense vitreous hemorrhage (Table 1).

The patients were followed monthly for eight to 16 months (average, 10 months; SD = 2.6).

The study was approved by the University of Athens institutional ethical committee on the basis of existing literature. Each patient was informed of the study purposes, the alternative therapeutic options, the natural history of the disease, the off-label use of bevacizumab and signed the relative consent form. All the recommendations for intravitreal injections were followed.¹¹

Results

In seven eyes, iris and anterior chamber angle neovascularization biomicroscopically disappeared following the first

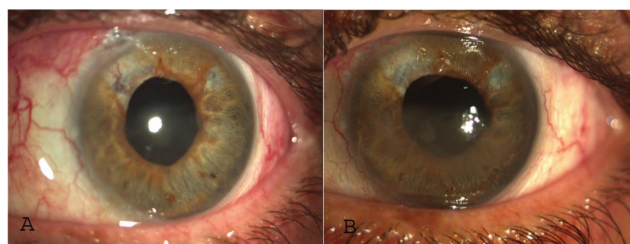

Figure 1 Case 1 **A)** On presentation and **B)** after first injection. Regression of iris neovascularization.

injection, in one eye following the second one, whereas the other three eyes required a third injection.

The average IOP at the end of the follow-up period was 16.1 mmHg (range 10 to 32 mmHg). The patient who had had two injections, had his IOP controlled without further treatment. In four patients, the IOP was normalized with the use of antiglaucoma drops. In two patients, the IOP remained refractory and necessitated a cyclodestructive procedure. Implantation of an Ahmed drainage valve was completed in four patients, of whom two needed additional topical medication. In one of the latter two, the IOP remained high despite maximum antiglaucoma medication and a cyclodestructive procedure was scheduled.

Reappearance of iris and angle neovascularization during the follow-up period was noted in five eyes. Noteworthy, further laser treatment was not possible in any of these eyes (Table 2).

No ophthalmic or systemic complications attributable to intravitreal injections were recorded, except insignificant conjunctival hematoma at injection site in some cases (Figures 1, 2).

Discussion

Intraocular bevacizumab has been tried as an adjunct treatment modality in anterior chamber neovascularization of various etiologies²⁻⁶ and the short term efficacy of intraocular injection on iris neovascularization and IOP is well proven.¹²⁻¹⁴

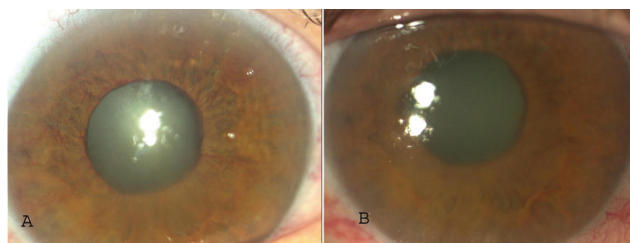

Figure 2 Case 3 **A)** On presentation, iris neovascularization. After three-month intravitreal injections of bevacizumab neovascularization disappears. **B)** Reappearance of neovascularization six months later.

Table 1 Patient data on presentation and treatment

Case No	Age	Gender	Eye	Etiology	IOP on presentation (mmHg)	Laser before	Anterior synechia (quadrants)	Avastin® (injections)
1	43	Male	OS	DM/Vit	45	+	–	++
2	63	Male	OS	CRVO	42	+	2/4	+
3	70	Female	OD	CRVO	32		4/4	+++
4	76	Male	OS	CRVO	38	+	4/4	+++
5	59	Female	OD	DM	42	+	3/4	+
6	23	Female	OD	DM	38	+	–	+
7	72	Male	OS	CRVO	32		4/4	+
8	69	Male	OS	CRVO	45		2/4	+
9	60	Male	OD	DM/Vit	48	+	4/4	+
10	70	Male	OD	CRVO	42		4/4	+++
11	77	Male	OD	DM	45	+	1/4	+
Average	62				40.82			
SD	16.11				5.29			

In a retrospective case series¹² that included six eyes of three patients, all eyes manifested marked regression up to complete disappearance of iris and angle neovascularization after a single intravitreal injection. In three out of six eyes IOP decreased, whereas in the remaining patients IOP remained refractory and cyclophotocoagulation was decided. In another retrospective study including 41 eyes with significant follow-up (13.3 months), the authors concluded that intravitreal bevacizumab is well-tolerated, effectively stabilizing iris neovascularization and controlling IOP in patients with iris neovascularization alone or early-stage neovascular glaucoma without angle closure. In advanced neovascular glaucoma, intravitreal bevacizumab could not control IOP but could be used adjunctively to improve subsequent surgical results.¹⁵

In our study, the intravitreal administration of bevacizumab in monthly intervals (one to three injections) resulted in considerable regression of iris and anterior chamber angle neovascularization. The results seem to be more favorable when “sufficient” elimination of retinal ischemia is attained, as was apparently the case in patient 1 following the reattachment of the retina. Iris neovascularization reappeared in all three eyes without laser treatment and in only two out of eight eyes that underwent PRP before or after intravitreal injection (Table 2).

Control of the IOP required additional medical treatment or surgical intervention in 10 out of 11 eyes. As a general trend, regression of iris neovascularization resulted in management of IOP without further treatment or with topical

Table 2 Follow up and final results

Case No	Age	Laser after	Follow-up (months)	Iris neovascularization	Final treatment	Final IOP (mmHg)
1	43		16		Nothing	14
2	63		13		Drops	16
3	70		11	Reappears	Cyclodestruction	10
4	76		10	Reappears	Ahmet	12
5	59	+	10		Drops	18
6	23	+	8		Drops	17
7	72		10	Reappears	Ahmet + drops	12
8	69	+	8		Ahmet	14
9	60		8	Reappears	Ahmet + drops	32
10	70		8	Reappears	Cyclodestruction	12
11	77	+	8		Drops	17
Average	62		10			16.11
SD	16.11		2.57			6.49

medical medication only (five of six cases), whereas recurrent neovascularization additionally required invasive treatments (valve implantation in two eyes and cyclodestruction in three eyes). The presence of extensive anterior synechiae predisposed to uncontrolled IOP that also demanded surgical intervention. Younger patients tended to respond better to treatment and develop less anterior synechiae (Tables 1 and 2).

The absence of ocular side effects or systemic complications is in agreement with the findings of a related metanalysis study comprising 127 eyes, which estimated that ophthalmic complications were under 0.78% without reported systemic complications.¹⁴

In conclusion, intraocular bevacizumab targets the basic pathophysiological mechanism of retinal and anterior chamber neovascularization and may serve as an adjunct to PRP in cases of neovascular glaucoma. In our study, anti-VEGF treatment enabled continuation of PRP in one eye and initiation of PRP in three eyes (Table 2), reducing neovascularization until vitreous hemorrhage subsided and iris became more pliable to mydriasis. In this context, intraocular bevacizumab appears to be effective in reducing iris and anterior chamber angle neovascularization and has a role in the management of neovascular glaucoma.

Disclosures

The authors report no conflicts of interest in this work.

References

1. Parodi M, Iacono P. Photodynamic therapy for neovascular glaucoma. *Ophthalmology*. 2005;112:1844–1845.
2. Avery R. Regression of retinal and iris neovascularization after intravitreal bevacizumab (Avastin®) treatment. *Retina*. 2006;26:351–354.
3. Davidorf F, Mouser G, Derick R. Rapid improvement of rubeosis iridis from a single bevacizumab (Avastin®) injection. *Retina*. 2006;26:354–356.
4. Paula S, Jorge R, Costa A, Rodrigues Mde L, Scott IU. Short-term results of intravitreal bevacizumab (Avastin®) on anterior segment neovascularization in neovascular glaucoma. *Acta Ophthalmol Scand*. 2006;84:556–557.
5. Grisanti S, Biester S, Peters S, Tatar O, Ziemssen F. Intracameral bevacizumab for iris rubeosis. *Am J Ophthalmol*. 2006;142:158–160.
6. Mason J, Albert M, Mays A, Vail R. Regression of neovascular iris vessels by intravitreal injection of bevacizumab. *Retina*. 2006;26:839–841.
7. Batioğlu B, Astam N, Özmert E. Rapid improvement of retinal and iris neovascularization after a single intravitreal bevacizumab injection in a patient with central retinal vein occlusion and neovascular glaucoma. *Int Ophthalmol*. 2008;28:59–61.
8. Lee SJ, Lee JJ, Kim SY, Kim SD. Intravitreal bevacizumab (Avastin®) treatment of neovascular glaucoma in ocular ischemic syndrome. *Korean J Ophthalmol*. 2009;23:132–134.
9. Hasanreisoglu M, Weinberger D, Mimouni K, et al. Intravitreal bevacizumab as an adjunct treatment for neovascular glaucoma. *Eur J Ophthalmol*. 2009;19:607–612.
10. Gupta V, Jha R, Rao A, Kong G, Sihota R. The effect of different doses of intracameral bevacizumab on surgical outcomes of trabeculectomy for neovascular glaucoma. *Eur J Ophthalmol*. 2009;19:435–441.
11. Jaisse G, Szurman P, Bartz-Schmidt K. Recommendation for the implementation of intravitreal injections – statement of the German Retina Society, the German Society of Ophthalmology (DOG) and the German Professional Association of Ophthalmologists (BVA). *Klin Monatsbl Augenheilkd*. 2005;225:390–395.
12. Iliev M, Domig D, Wolf-Schnurrbusch U, Wolf S, Sarra G. Intravitreal bevacizumab (Avastin®) in the treatment of neovascular glaucoma. *Am J Ophthalmol*. 2006;142:1054–1056.
13. Andrijević-Derk B, Vatauk Z, Bencić G, Novak-Laus K, Mandić Z. Intravitreal bevacizumab for neovascular glaucoma. *Acta Clin Croat*. 2008;47:175–179.
14. Martínez-Carpio PA, Bonafonte-Márquez E, Heredia-García CD, Bonafonte-Royo S. Efficacy and safety of intravitreal injection of bevacizumab in the treatment of neovascular glaucoma: systematic review]. *Arch Soc Esp Oftalmol*. 2008;83:579–588.
15. Wakabayashi T, Oshima Y, Sakaguchi H, et al. Intravitreal bevacizumab to treat iris neovascularization and neovascular glaucoma secondary to ischemic retinal diseases in 41 consecutive cases. *Ophthalmology*. 2008;115:1571–1580.

Clinical Ophthalmology

Publish your work in this journal

Clinical Ophthalmology is an international, peer-reviewed journal covering all subspecialties within ophthalmology. Key topics include: Optometry; Visual science; Pharmacology and drug therapy in eye diseases; Basic Sciences; Primary and Secondary eye care; Patient Safety and Quality of Care Improvements. This journal is indexed on

Submit your manuscript here: <http://www.dovepress.com/clinical-ophthalmology-journal>

Dovepress

PubMed Central and CAS, and is the official journal of The Society of Clinical Ophthalmology (SCO). The manuscript management system is completely online and includes a very quick and fair peer-review system, which is all easy to use. Visit <http://www.dovepress.com/testimonials.php> to read real quotes from published authors.