

Response of Scalp and Skull Metastasis to Anti-PD-1 Antibody Combined with Regorafenib Treatment in a Sorafenib-Resistant Hepatocellular Carcinoma Patient and a Literature Review

Xin Long ^{*}, Lei Zhang ^{*}, Wen-qiang Wang, Er-lei Zhang, Xing Lv, Zhi-yong Huang

Hepatic Surgery Center, Tongji Hospital, Tongji Medical College, Huazhong University of Science and Technology, Wuhan, 430030, People's Republic of China

^{*}These authors contributed equally to this work

Correspondence: Zhi-yong Huang, Hepatic Surgical Center, Tongji Hospital, Tongji Medical College, Huazhong University of Science and Technology, 1095 Jie Fang Avenue, Wuhan, 430030, People's Republic of China, Tel +86 27-83665392, Fax +86 27-83663432, Email zyhuang126@126.com



Background: Scalp and skull metastasis of hepatocellular carcinoma (HCC) is extremely rare. Modalities for the treatment of this disease include craniotomy, radiotherapy and chemotherapy, which are unsatisfactory. We report a case of HCC with scalp and skull metastasis and review similar cases from the literature to accumulate experience for better management of this type of HCC metastasis.

Case Presentation: A 54-year-old female was diagnosed with advanced HCC with posterior portal vein tumor thrombus (PVTT) at admission. She received laparoscopic microwave therapy for a large tumor in Segment 6, which was then followed by sorafenib therapy. One year later, sorafenib resistance developed, metastasis occurred in the scalp and skull, left sacroiliac joint, and lung; PVTT extended into the main portal vein and alpha-feta protein (AFP) levels exceeded 65,000 ng/mL. Systemic therapy was then substituted by regorafenib combined with sintilimab. Three months later, AFP decreased to 2005 ng/mL; meanwhile, skull and lung metastatic lesions shrank significantly. Furthermore, both lump and limp disappeared. One year after the combination of regorafenib and sintilimab, skull and lung metastasis, and PVTT were completely relieved. Moreover, primary liver lesions showed no sign of activity. With comprehensive therapy, the patient has survived for 5 years and 7 months.

Conclusion: Sorafenib-regorafenib sequential treatment combined with sintilimab is safe and effective when used to treat HCC skull metastasis, for which high-level evidence is needed to support this treatment strategy.

Keywords: hepatocellular carcinoma, scalp and skull metastasis, sorafenib-resistant, anti-PD-1 antibody, regorafenib

Introduction

Primary liver cancer can seriously influence life expectancy and quality of life. Liver cancer is the sixth most common malignancy and the third leading cause of mortality worldwide.¹ Approximately 45% of new cases and 47% of deaths of hepatocellular carcinoma (HCC) occur in China, which, respectively, ranks liver cancer fourth in the incidence of the most common cancer and second among cancer-induced deaths in the country.^{2,3} HCC accounts for 90% of primary liver cancers³ and is closely related to liver cirrhosis and results from various factors, such as chronic viral hepatitis including hepatitis B virus (HBV) and hepatitis C virus (HCV) infection, excessive alcohol consumption, non-alcoholic steatohepatitis (NASH), parasite infection including liver *flukes* and *schistosomes* in endemic regions, long-term consumption of food and water contaminated with aflatoxins, family history of liver cancer, as well as genetic alterations.^{1,4} The underlying pathobiology and molecular mechanisms of HCC have been widely investigated but have not been completely clarified.¹ However, the diagnostic criteria are well established and include history of liver disease, elevated tumor

markers, and typical imaging findings.⁵ However, HCC is mostly found at an advanced stage, and the patients lose the opportunity to receive curative therapies.⁶

Controversies regarding treatment for advanced HCC persist between eastern and western guidelines.^{7–9} The China's liver cancer staging (CNLC) system recommends TACE, systemic treatment, liver resection as well as radiotherapy for HCC with vascular invasion, and systemic treatment, TACE and radiotherapy for HCC with extrahepatic metastasis.¹⁰ Only systemic therapy is recommended for advanced HCC in the Barcelona Clinic Liver Cancer (BCLC) system.⁹ However, systemic therapy is the cornerstone of treatment for advanced HCC.

Sorafenib, challenged by several studies which have yet failed, was prominent as systemic therapy between 2007 and 2017.¹¹ In 2018, the REFLECT study introduced lenvatinib, another first-line tyrosine kinase inhibitor (TKI) for unresectable HCC, especially for HBV-induced patients.¹² TKIs combined with immune checkpoint inhibitors (ICIs), such as atezolizumab with bevacizumab and sintilimab plus IBI305 (a bevacizumab biosimilar), outperformed the therapeutic efficacy of sorafenib and subsequently emerged as super first-line options for unresectable HCC.^{13–15} Given the success of the clinical trials, TKIs plus ICIs have become the focus of growing research, involving lenvatinib plus pembrolizumab (LEAP-002) (see ClinicalTrials.gov for trial information: NCT03713593), lenvatinib plus nivolumab (Study 117) (ClinicalTrials.gov: NCT03418922), and regorafenib plus pembrolizumab.¹⁶ Furthermore, regorafenib is considered the first choice for second-line systemic therapy if disease progresses on sorafenib treatment.^{11,17} Other second-line treatments include ramucirumab (when AFP is >400 ng/mL), cabozantinib, pembrolizumab, tislelizumab, and apatinib.^{10,18}

With the appearance of new agents and the publication of clinical trial results, first- and second-line treatment options have become plentiful for advanced HCC.¹⁹ Moreover, there is no specific marker for HCC management, which reduces the difficulty of drug selection.²⁰ Therefore, selection of first- and second-line drugs or different combinations largely depends on personal experience and following of guidelines. Previously, we reported an advanced HCC case with liver recurrence and lung metastasis 18 months after radical resection, which was completely relieved after treatment with sorafenib followed by regorafenib plus sintilimab.²¹ Based on our experience of using TKIs and ICIs, we describe a special case with skull and lung metastasis, and portal vein invasion, classified as IIIb in CNLC system and stage C in BCLC system, which was successfully managed by systemic therapy, with a review of the related literature. These findings will hopefully contribute to the therapeutic options available for treatment of advanced HCC, particularly for skull metastasis.

Case Report

A female patient aged 54 years with HCC and portal vein tumor thrombus, classified as Barcelona clinic liver cancer (BCLC) stage C, was admitted to our department in July 2018. The patient had been diagnosed with HCC and HBV-induced hepatic cirrhosis 2 years prior and received ten courses of transhepatic arterial chemotherapy and embolization. Entecavir had been used as an antiviral agent at another medical center before presentation to our medical group. On admission, the patient presented with good performance status. Physical examination failed to reveal any obvious positive signs. The patient did not report any history of hypertension, diabetes mellitus, drug allergy, or tuberculosis except for the more than 10 years history of HBV infection with antiviral therapy with lamivudine and adefovir, which were replaced by entecavir upon development of drug resistance. She received an ectopic pregnancy surgery in 1989. Blood examination showed AFP levels of 46,502 ng/mL, liver function indices including aspartate aminotransferase (AST), alanine aminotransferase (ALT), total bilirubin (TB), and albumin were within normal ranges. Liver function was classified as Child-Pugh A. Hepatitis B infection markers of HBsAg, HBeAg, and HBcAb were positive. The HBV-DNA load was less than 100 IU/mL. Liver magnetic resonance imaging (MRI) after admission showed multiple lesions in the right lobe, the largest of which was located in Segment 6 with a diameter of around 50 mm (Figure 1), and a tumor thrombus in the right posterior portal branch (Figure 1). Ultrasonography confirmed the above findings. Magnetic resonance imaging (MRI) and ultrasonography identified hepatic cirrhosis and presentation of portal hypertension consisting of enlargement of portal vein, splenomegaly, and esophagogastric varices. Chest computed tomography (CT) demonstrated no sign of metastasis (Figure 2). Gastroscopy revealed severe esophagogastric varices and multiple gastric ulcers. Therefore, the main diagnosis of the patient after evaluation was one of the liver multiple HCC with portal

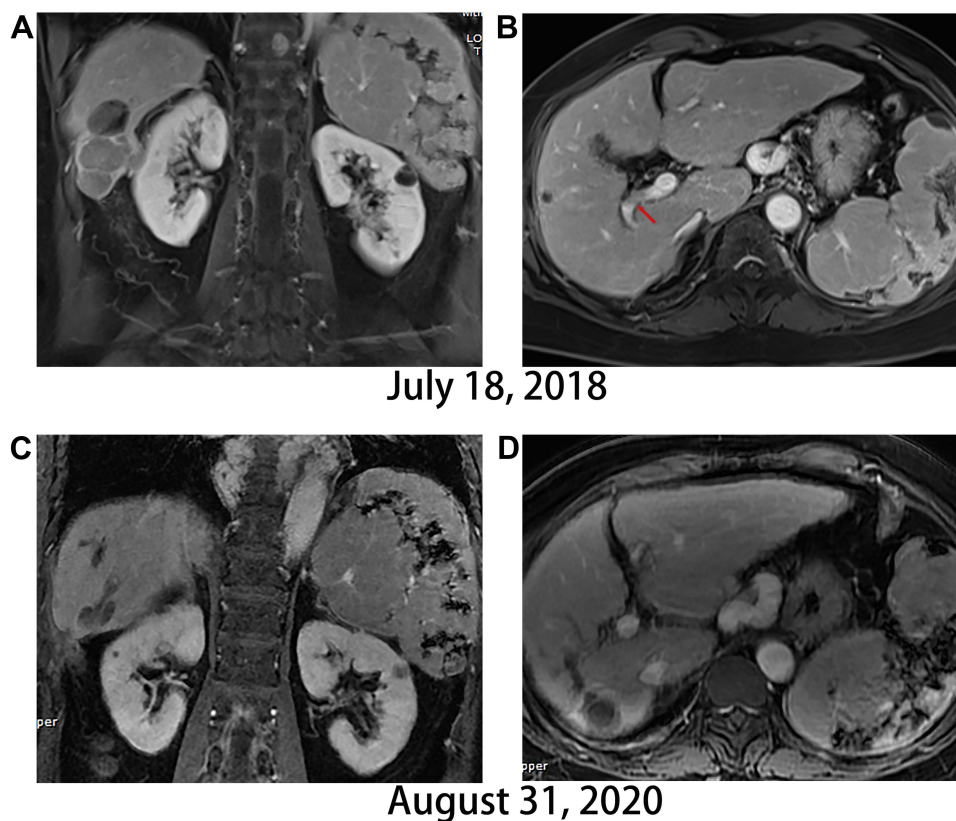

Figure 1 Contrast imaging of primary liver lesions on MRI subsequent to sorafenib-regorafenib therapy combined with sintilimab. **(A)** The largest liver lesion in Segment 6 at admission. **(B)** A posterior portal vein tumor thrombus indicated by the arrow at admission. **(C)** Tumor in Segment 6 is rendered inactive by treatment. **(D)** Disappearance of PVTT.

vein tumor thrombus (PVTT) and suspected lung metastasis (BCLC C), HBV-induced hepatic cirrhosis, and portal hypertension. Sorafenib, 400 mg, twice per day, was recommended at that time.

To alleviate tumor load, the patient underwent laparoscopic microwave therapy of the tumor in Segment 6. Three months later, levels of AFP decreased to 1453 ng/mL. Unfortunately, the patient developed a complication due to perforation in the hepatic flexure of the colon and was obligated to undergo an ileostomy. The patient recovered well after the surgery. In April 2019, 1 year after receiving sorafenib therapy, AFP values decreased to 29.42 ng/mL; however, the lesion in Segment 6 began to enlarge (Figure 3). The patient exhibited hypertension, proteinuria, diarrhea, and hand-foot syndrome which manifested as red spots, swelling, pain in the palms of the hands and soles of the feet 2 months after using sorafenib, but she was able to endure all of the side effects with appropriate symptomatic treatment. In June 2019, the levels of AFP increased to 95 ng/mL and the lesion in Segment 6 continued to increase in size. At the 3-month follow-up, levels of AFP exceeded 60,500 ng/mL; PVTT was extended into the main portal vein (Figure 3), and lung metastasis (Figure 2) and scalp metastasis presented as a frontal lump and bone lesions including skull and left sacroiliac joint leading to a limp were observed (Figure 4). Considering the tumor progression observed following treatment of sorafenib, regorafenib was recommended, and sintilimab (200 mg per 3 weeks) was also introduced as anti-PD-1 therapy. After treatment with sintilimab for three rounds and its combination with regorafenib (160 mg per day), AFP levels decreased to 2005 ng/mL (Figure 5); meanwhile, the skull and lung metastatic lesions shrank (Figures 2, 4 and 5). Besides, both the lump and limp disappeared. During the combined treatment of regorafenib and sintilimab, a high fever (exceeding 39°C) appeared but could be controlled by dexamethasone. Due to the outbreak of Coronavirus disease 2019 (COVID-19), the patient was unable to visit hospital; thus, targeted and immune therapies were suspended. The patient revisited our medical centre in August 2020, approximately 7 months later. Amazingly, AFP had returned to normal levels at 0.89 ng/mL (Figure 5). The skull and lung metastasis and PVTT disappeared (Figures 1, 2 and 4). The tumor

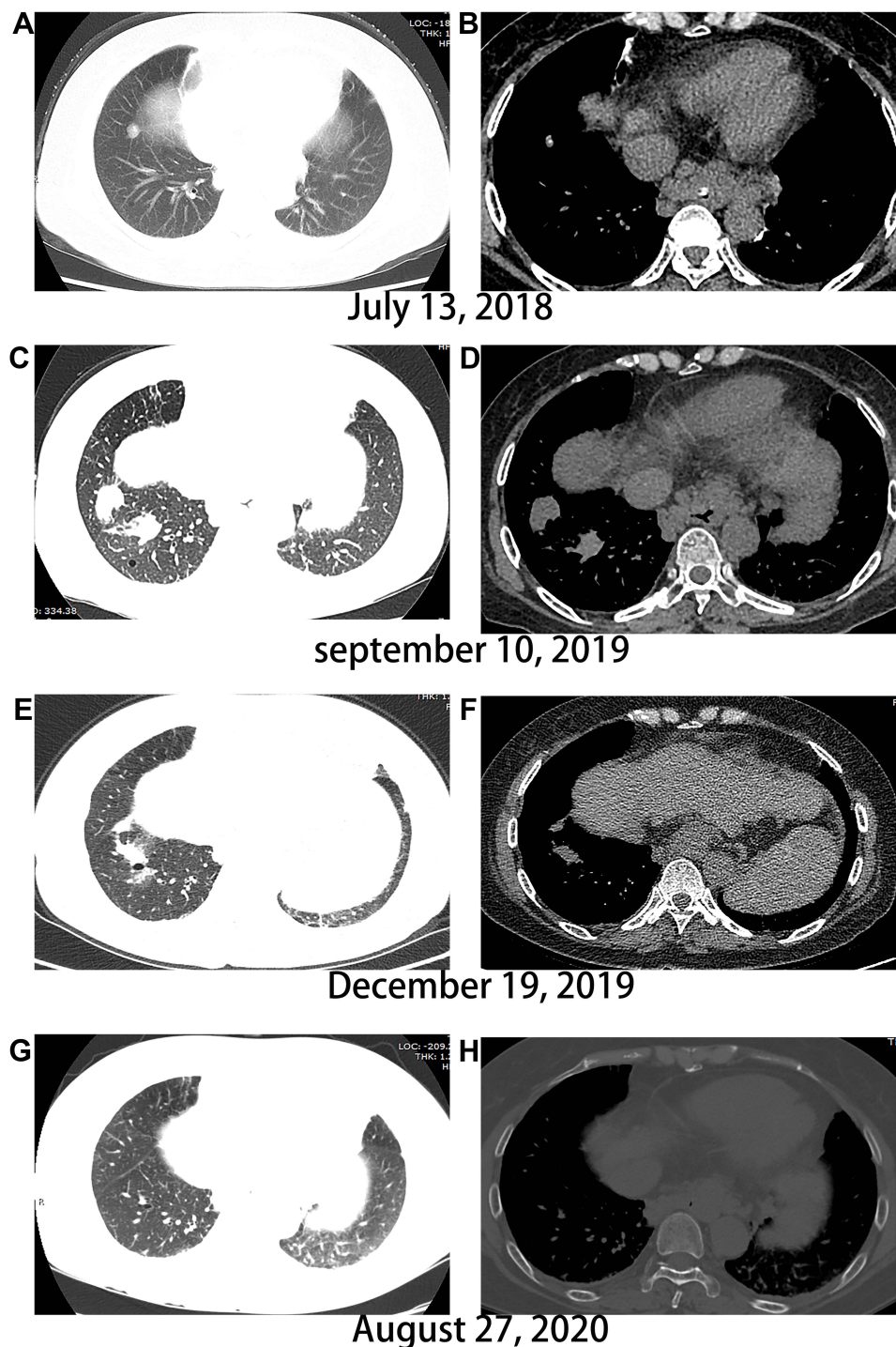

Figure 2 Evolution of HCC lung metastasis. (A and B) No signs of metastasis at admission, (C and D) Multiple lung lesions after therapy with sorafenib for 1 year, (E and F) Volume of lung lesions decrease after treatment with regorafenib combined with sintilimab for 3 months. (G and H) Complete remission of lung metastasis.

size also reduced significantly in the right lobe of the liver and was inactive (Figure 1). During hospitalization, the ileostomy was closed, and then, the patient continued with treatment using regorafenib and sintilimab. The patient then returned to the local referral hospital and the use of the combination lasted 8 months and then ceased in April 2021 after visiting our clinics, as a result of severe liver function damage that was graded 3 to 4 in terms of adverse reactions. The liver function recovered with the use of dexamethasone and liver-protecting agents in the local hospital. The follow-up

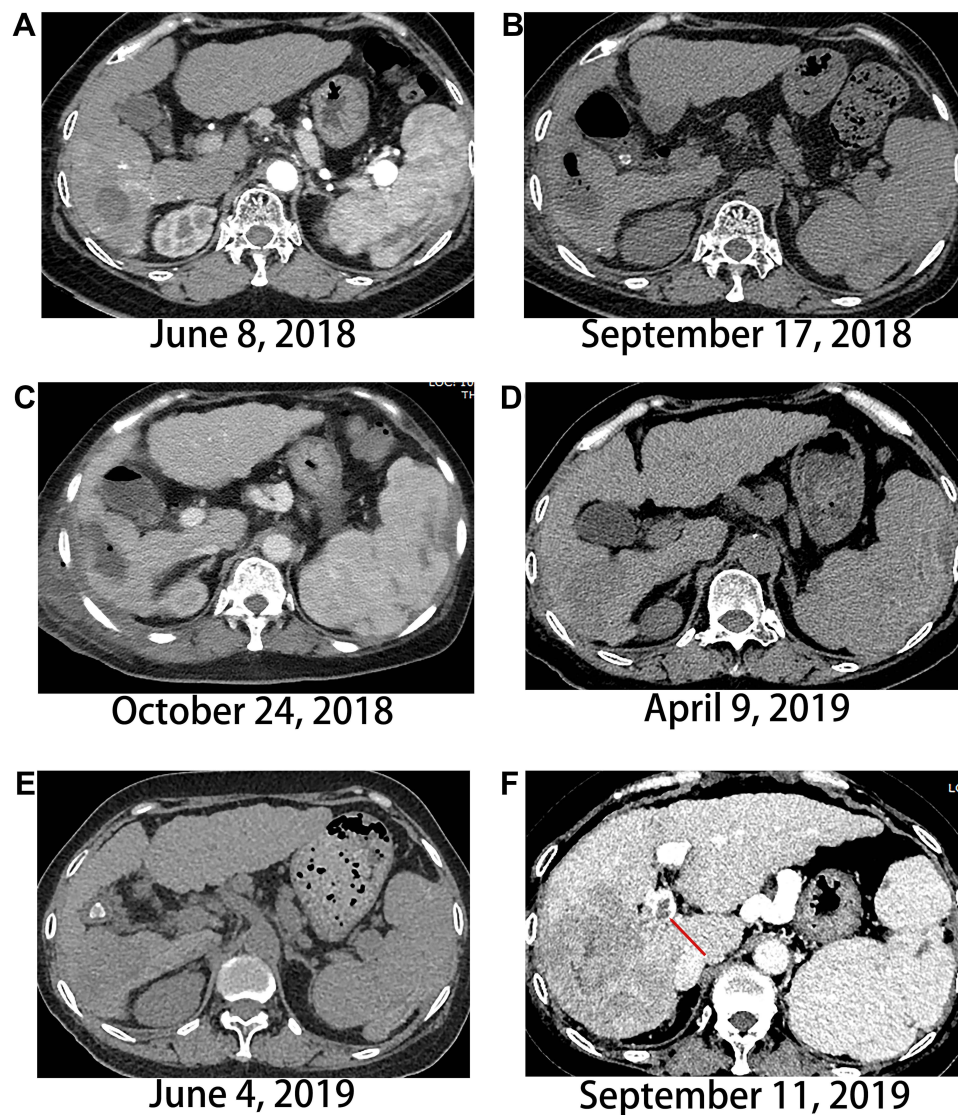

Figure 3 Evolution of the primary liver lesion on computed tomography. (A) Liver lesion in Segment 6 at admission, (B and C) Changes in the segment 6 lesion post-microwave irradiation, (D and E) The tumor continually progresses. (F) Main portal vein tumor thrombus emerges. Red arrow indicates main portal vein tumor thrombus.

results revealed that AFP values were normal; ultrasonography only indicated cirrhotic nodules in the liver; bone and lung metastases were absent.

Discussion

Distant metastasis of HCC, as an indicator for poor quality of life and survival, is quite common, with an incidence as high as 72%.²² The lung is the most common metastatic site of HCC, followed by intra-abdominal lymph nodes, and bone.²³ HCC is prone to metastasize to vertebrae, spine, pelvis and ribs, as well as long bones, but rarely to the skull.²⁴ We present a case with scalp and skull metastasis, which was successfully managed by TKIs combined with an immune checkpoint inhibitor. Furthermore, we reviewed reported cases of HCC with skull metastasis, to increase the knowledge base of experience regarding diagnosis and treatment of advanced HCC with skull metastasis. Our case is a 54-year-old female with HBV infection, which is in line with the basic characteristics of HCC.

All the HCC cases with scalp and skull metastasis, from 1992 to 2020, were extracted from PubMed and reviewed (Table 1). The age of the 27 patients (4 females and 23 males) ranged from 52 to 77 years, with a mean age of 59 years. The dominant risk factor related to HCC was HBV infection, followed by HCV, alcohol abuse, and parasitic disease,

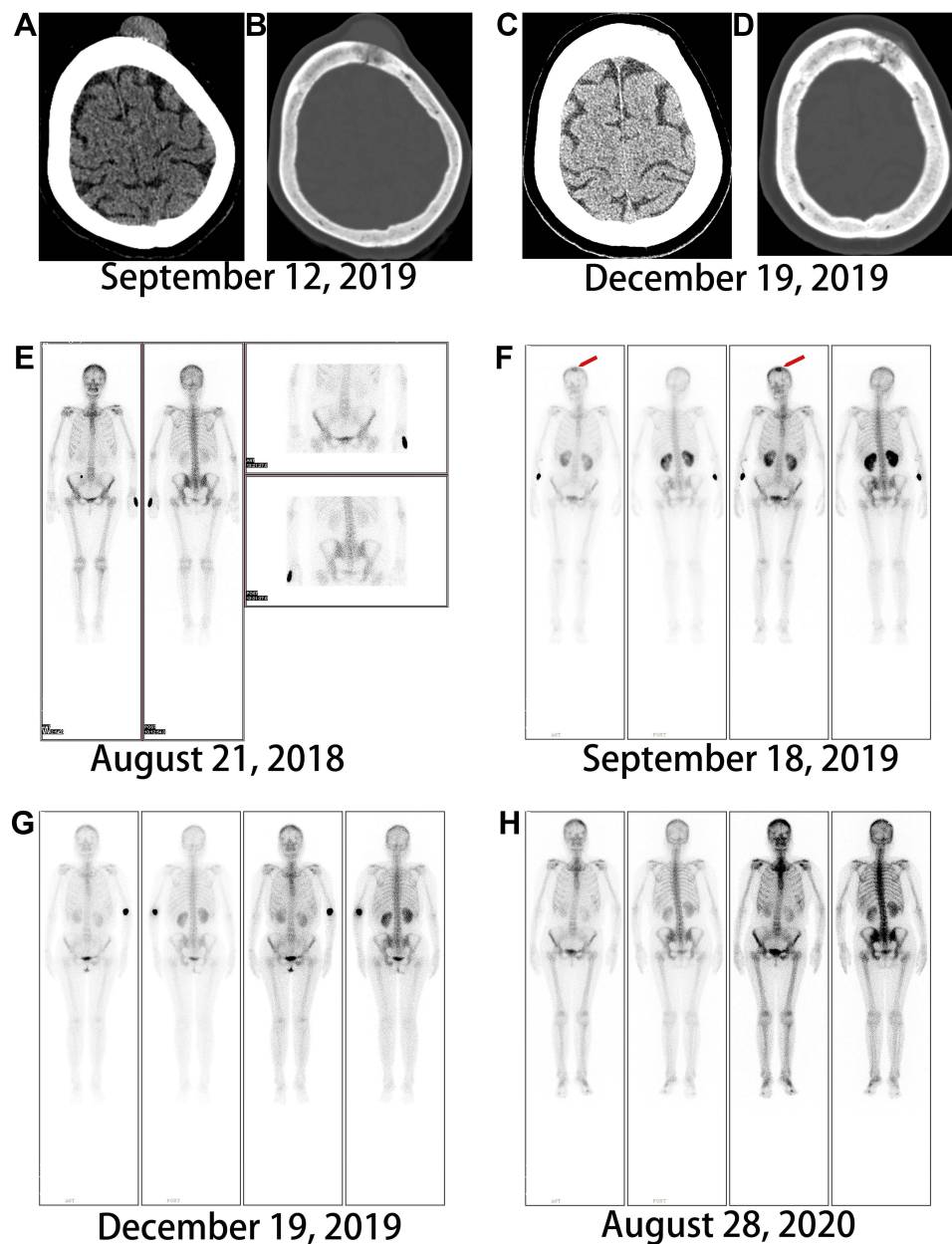

Figure 4 Evolution of the scalp and skull metastasis on computed tomography and whole-body bone scan by single-photon emission computed tomography (SPECT) using ^{99m}Tc . (A and B) the scalp and skull metastases occur on the frontal site, (C and D) the scalp and skull lesions shrink significantly, (E) SPETCT shows no active signal at admission, (F) SPECT indicates frontal skull marked by arrow, left sacroiliac joint, and left iliac increased radioactivity, (G and H) radioactivity of the skull disappears.

which was in agreement with HCC epidemiology.¹ Most patients present with a scalp mass involving the scalp and skull, several of whom describe this as the chief complaint provoking them to seek medical help, followed by definitive diagnosis of metastatic HCC by surgery or biopsy. As the rupture of the tumor led to an epidural hematoma, five patients showed progressive headache, nausea, vomiting, dizziness, or unconsciousness; one patient reported a visual defect, and another presented left-sided hemiparesis, due to tumor compression of the brain tissue. Fortunately, our patient presented a head lump without nervous symptoms. Based on primary tumors with vascular invasion, distant metastatic lesions, such as lung, adrenal glands, and bone, and history of HCC, diagnosis of skull metastasis is not difficult to make. However, two of the cases showed no signs of primary or metastatic lesions, which undoubtedly added difficulty to the diagnosis, which was finally defined by craniotomy.^{25,26} In the reported cases, 59.3% (16/27) of the patients accepted craniotomy, 18.5% (5/27) biopsy, 29.6% (8/27) radiotherapy, 11.1% (3/27) chemotherapy, 7.4% (2/27) systemic therapy, sorafenib,

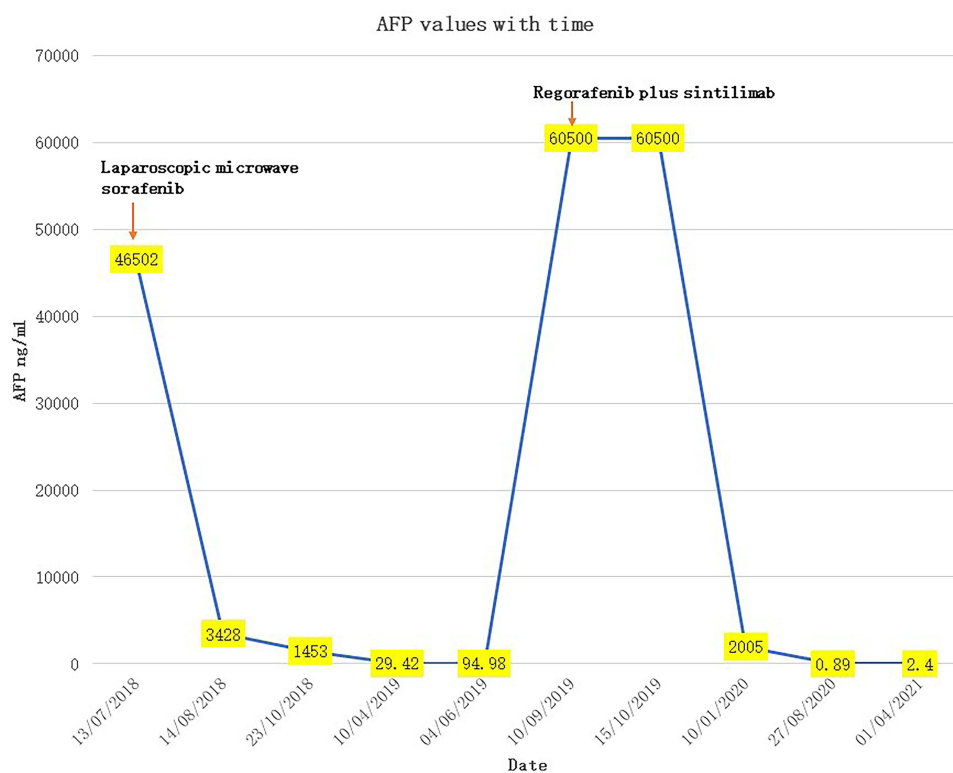

Figure 5 AFP levels over time. The first red arrow indicates the treatment of laparoscopic microwave and sorafenib after finding AFP level is 46,502 ng/mL, and second red arrow indicates the use of regorafenib and sintilimab after AFP level elevates to more than 65000ng/mL.

and 7.4% (2/27) only best supporting care (BSC). In addition, 11.1% (3/27) of the patients received TACE for primary lesions. Surgery is the main approach to treat skull metastasis, accompanied by radiotherapy, chemotherapy, and other measures, which do not achieve satisfactory results. The follow-up periods ranged from 5 days to 26 months and 68.4% (13/19) died of multi-organ failure or liver failure. As shown in Table 1, craniotomy increased the risk of death. Conversely, patients receiving radiotherapy seem to have better survival compared to patients subject to surgery alone. For our patient, scalp and skull metastases disappeared 3 months after receiving regorafenib and sintilimab treatment. At the time of writing, 29 months has passed, and no signs of recurrence were detected. Thus, our patient was the first case of HCC skull metastasis remission without surgery and had the longest survival time compared to the previously reported cases.

Primary HCC metastasizing to distant sites is a multiple and complex process. Cancer cells acquire the ability of epithelial to mesenchymal transition (EMT) in order to exude from basement membrane; cells then enter the blood stream or lymphatic vessels and become circulating tumor cells (CTC) that reach metastatic sites, by adhering, anchoring, and exuding across blood vessels. Mesenchymal–epithelial transition (MET) allows cancer cells to adapt to the new environment and form metastatic lesions.²⁷ The underlying mechanisms of HCC cells involve cells breaking away from the primary site, which then escape from immune surveillance in case of elimination, selectively migrate to the bone microenvironment, and survive. Although several cellular and animal models of HCC bone metastasis have been established to explore these issues, the underlying mechanisms remain unclear.^{28,29} Furthermore, trauma sites of the skull are prone to be the destination of HCC metastasis, which is attributed to the skeletal wound healing microenvironment containing vascular endothelial growth factor (VEGF), tumor growth factor- β (TGF- β), and basic fibroblast growth factor (bFGF), which promote metastasis.^{26,30} This phenomenon warrants deeper investigation.

Angiogenesis and immune escape are two hallmarks of cancer.²⁷ VEGF is able to increase vascular permeability and promote extracellular matrix degeneration, vascular endothelial cell migration and proliferation, and angiogenesis, which in turn plays an important role in the invasion and metastasis of cancer.³¹ Thus, the current first- and second-line target

Table 1 Clinical Characteristics of the Reported HCC Scalp and Skull Metastasis

No.	Reference	Year	Age	Sex	Risk Factor	Manifestation	Primary Lesion	Vascular Invasion	Skull Spread	Involvement	Other Spread	Management	Follow-Up	Prognosis
1	Sanders et al ⁴⁰	2020	77	F	HBV	Scalp mass	Multiple, infiltrative	None	Frontal region	Scalp, skull	None	BSC	2 months	Expired
2	Sadik et al ⁴¹	2019	54	M	HCV	Scalp mass	Single	IVC, RAT	Superior sagittal sinus	Scalp, skull	Lung, rib	Craniotomy	26 days	Expired
3	Han et al ²⁵	2017	66	M	SJ	Scalp mass, headache, dizziness	None	None	Left occipital region	Scalp, skull, dura	None	Selective embolization, craniotomy	9 months	Alive
4	Ferraz et al ⁴²	2016	55	M	None	Scalp mass with local pain	Single, infiltrative	None	Right frontal region	Scalp, skull	Clavicle, sternum, hip, lumbar spine	Craniotomy, radiotherapy	6 months	Expired
5	Kim et al ⁴³	2015	41	M	ND	Sudden headache, vomiting, drowsiness	Multiple	ND	Right occipital region	Skull, epi-dura	Ribs, pelvis	BSC	4 months	Expired
6	Subasinghe et al ⁴⁴	2015	56	M	None	Scalp mass	Single	None	Occipital region	Scalp, skull	Left scapula	Excision of the scalp mass, RFA for liver mass	ND	ND
7	Susheela et al ⁴⁵	2015	40	M	HBV	Scalp mass	Multiple	ND	Frontal region	Scalp, skull	Lung, dorsal vertebrae	Radiotherapy, sorafenib	12 months	Expired
8	Chye et al ⁴⁶	2015	69	F	HCV	Headache, nausea, vomiting, dizziness	Single	None	Left temporal region	Scalp, skull, epi-dura, dura	None	Radiotherapy for brain, TACE for liver mass	ND	ND
9	Guo et al ⁴⁷	2014	49	M	HBV	Scalp mass	Single	None	Right parietal-occipital region	Scalp, skull	None	Craniotomy, TACE for liver mass	18 months	Expired
10	Azarpira et al ⁴⁸	2014	38	M	HBV	Scalp mass	None	None	Right temporal region	Scalp, skull, dura	None	Radiotherapy, chemotherapy	3 months	Alive

11	Turan et al ⁴⁹	2013	70	M	HBV	Scalp mass	Single	None	Frontal region	Scalp, skull	Lung, adrenal glands, ribs, lumbar vertebrae, and pelvis	Craniotomy, sorafenib	11 months	Expired
12	Brunetti et al ⁵⁰	2012	79	M	ND	Scalp mass	Multiple	ND	Parietal-occipital region	Scalp, skull	Mandible	Biopsy	ND	ND
13	Ermis et al ⁵¹	2012	72	M	HCV	Scalp mass	Multiple	PVTT	Right frontal-parietal region	Scalp, skull	Thoracic vertebrae, ribs, sternum, right sacroiliac joint	Biopsy	ND	ND
14	Goto et al ⁵²	2010	56	M	HBV	Scalp mass	Multiple	None	Left occipital-temporal region	Scalp, skull	Thoracic vertebrae	Radiotherapy for brain, TACE for liver mass	ND	Expired
15	Woo et al ⁵³	2010	46	M	ND	Severe headache, unconsciousness	ND	ND	Right temporal region	Skull, epi-dura, dura	ND	Craniotomy	5 days	Expired
16	Fukushima et al ²⁶	2010	58	M	ND	Scalp mass	None	None	Left temporal region	Scalp, skull	None	Craniotomy	ND	ND
17	Kanai et al ⁵⁴	2009	56	M	HCV	Severe headache, unconsciousness	Single, huge	None	Left occipital region	Scalp, skull, epi-dura	ND	Craniotomy	21 days	Expired
18	Shim et al ⁵⁵	2008	71	M	HCV, alcohol	Scalp mass	Two	None	Occipital region	Scalp, skull	None	Craniotomy, TACE for liver mass	9 months	Alive
19	Hsu et al ⁵⁶	2008	53	M	HBV	Scalp mass, visual field defect	Multiple	None	Left parietal-occipital region	Scalp, skull, epi-dura	None	TACE, craniotomy, radiotherapy	10 months	Alive
20	Hsieh et al ⁵⁷	2006	46	M	HBV	Scalp mass	None	None	Left frontal region	Scalp, skull	Spine, left femur	Craniotomy, radiotherapy, chemotherapy	15 months	Alive

(Continued)

Table 1 (Continued).

No.	Reference	Year	Age	Sex	Risk Factor	Manifestation	Primary Lesion	Vascular Invasion	Skull Spread	Involvement	Other Spread	Management	Follow-Up	Prognosis
21	Simone et al ³⁰	2005	61	M	HCV	Scalp mass	Multiple	None	Left parietal region	Scalp, skull	Sternum, lung	Craniotomy, chemotherapy	ND	ND
22	Nam et al ⁵⁸	2005	65	M	HCV, alcohol	Scalp mass	Multiple	None	Frontal region	Scalp, skull, dura	Sternum, ribs	Biopsy, radiotherapy	26 months	Alive
23	Jegou et al ⁵⁹	2004	55	M	ND	Scalp mass	Single	None	Left frontal region	Scalp, skull	Adrenal gland	Biopsy	ND	ND
24	Chan et al ⁶⁰	2004	75	F	None	Scalp mass	Single	None	Right frontal region	Scalp, skull	None	Craniotomy	ND	ND
25	Torres et al ⁶¹	2002	66	F	HCV	Scalp mass	Two	None	Occipital region	Scalp, skull	None	Biopsy	42 days	Expired
26	Hayashi et al ⁶²	2000	70	M	ND	Left-sided hemiparesis	ND	ND	Right parietal region	Scalp, skull, epi-dura	ND	Craniotomy	2 months	Expired
27	Nakagawa et al ⁶³	1992	52	M	ND	ND	ND	ND	ND	Scalp, skull, epi-dura	ND	Craniotomy	ND	Expired

Abbreviations: F, female; M, male; ND, not described; BSC, best supportive care; IVC, inferior vena cava; RFA, radiofrequency ablation; PVTT, portal vein tumor thrombus; S.J., Schistosoma japonicum; RAT, right atrium thrombus.

drug treatments, including sorafenib, lenvatinib, donafenib, regorafenib, apatinib, ramucirumab, and cabozantinib, for treating advanced HCC, are designed to block the VEGF signaling pathway.^{32–34} Monotherapy for advanced HCC is unsatisfactory as sorafenib only prolongs median overall survival (OS) by 2.8 months compared to placebo, lenvatinib is non-inferior to sorafenib, and the median OS of donafenib is just 12.1 months although it is superior to sorafenib.^{12,32,35} Given the systemic blockade of tyrosine kinases, adverse events (such as hand-foot skin reactions, hypertension, proteinuria, diarrhea, and weight loss) have been reported,^{12,32,36} which were also manifest in our patient but were controlled by symptomatic treatment. Moreover, drug resistance is an unavoidable issue when using target therapy because of the remarkable heterogeneity of HCC. Because drug resistance occurs and given the uncertain duration of TKI treatment, there is no protocol to guide switching drugs from a number of available first- and second-line TKIs after the primary TKI resistance has developed. In our case, sorafenib resistance appeared after 11 months, and treatment was switched to regorafenib in accordance with effective and accomplished clinical trial protocols (RESORCE).¹⁷

ICIs targeting PD-1 on immune cells and its ligand PD-L1 on tumor cells have shown efficacy in managing advanced HCC but are currently classified as second-line options and are used as monotherapy.³⁷ In addition, the combined use of ICIs induces elevation of autoantibodies and inflammatory cytokines, which activate T cells to attack normal tissues, potentially leading to immune-related adverse events (irAEs) including thyroiditis, pneumonia, myocarditis, and hepatitis.³⁸ irAEs also occurred in our patient, which manifested as high fever, the presence of an itchy maculopapular rash over the entire body, and severe liver function damage with elevated bilirubin levels that directly resulted in the suspension of target and immune therapy.

Blockade of VEGF not only suppresses angiogenesis but also inhibits functions of regulatory T (Treg) cells, myeloid-derived suppressor cells (MDSCs) and tumor-associated macrophages (TAMs), up-regulates PD-L1 expression on endothelial cells (ECs) and tumor cells and turns the immunosuppressive microenvironment into an anti-tumor microenvironment.³⁹ This finding justified why anti-angiogenic therapy could enhance cancer immunotherapy and why the combination of atezolizumab (anti-PD-L1 antibody) with bevacizumab (anti-VEGF antibody) allows advanced HCC patients to achieve a significantly prolonged OS and progression-free survival,¹⁴ which has also been verified by sintilimab plus IBI305 treatment.¹⁵ In our previous study, a postoperative patient with liver recurrence and lung metastasis achieved complete remission using sorafenib-regorafenib sequential therapy combined with sintilimab.²¹ The same combination was applied to the case presented herein, surprisingly, skull metastasis disappeared after 3 months and lung metastasis after 1 year. Fortunately, the skull and lung metastases of our patient are currently still in the state of persistent complete remission even after discontinuing regorafenib and sintilimab. How long the non-tumor state will last and what type of therapeutic option should be chosen if recurrence was to occur remain unknown.

This study holds the potential that regorafenib plus sintilimab is an ideal means to manage HCC skull or lung metastasis, especially for patients with sorafenib resistance. However, this report belongs to case observation and personal clinical experience, which is unable to provide high-level evidence, and therefore is the main limitation of this study. At present, the ongoing clinical trials of regorafenib combined with PD-1/PD-L1 inhibitors for advanced HCC include nivolumab, tislelizumab and pembrolizumab, except sintilimab, which makes the promising combination of regorafenib and sintilimab worth studying to clinical researchers.

Conclusion

Regorafenib combined with sintilimab is safe and effective when used to treat HCC skull metastasis and is a treatment strategy that warrants evaluation in high-level clinical trials.

Informed Consent

The patient and her family provided informed consent for the case details and images to be published. Our institution approved the publication of the details of this case.

Acknowledgments

This work was funded by The National Natural Science Foundation of China (No. 81803175), Chen Xiao-ping Foundation for the Development of Science and Technology of Hubei Province, China (No. CXPJJH11900001-

2019345), and Foundation of Tongji Hospital, Tongji Medical College, Huazhong University of Science and Technology, China (No. 2017B001).

Disclosure

The authors report no conflicts of interest in relation to this work.

References

- Llovet JM, Kelley RK, Villanueva A, et al. Hepatocellular carcinoma. *Nat Rev Dis Primers*. 2021;7(1):6. doi:10.1038/s41572-020-00240-3
- Cancer incidence and mortality statistics worldwide and by region. Available from: <https://gco.iarc.fr/today/data/factsheets/cancers/11-Liver-fact-sheet.pdf>. Accessed June 23, 2022.
- Sung H, Ferlay J, Siegel RL, et al. Global cancer statistics 2020: GLOBOCAN estimates of incidence and mortality worldwide for 36 cancers in 185 countries. *CA Cancer J Clin*. 2021;71(3):209–249. doi:10.3322/caac.21660
- Akinyemiju T, Abera S, Ahmed M, et al. The burden of primary liver cancer and underlying etiologies from 1990 to 2015 at the global, regional, and national level: results from the global burden of disease study 2015. *JAMA Oncol*. 2017;3(12):1683–1691. doi:10.1001/jamaoncol.2017.3055
- Kudo M, Izumi N, Kokudo N, et al. Management of hepatocellular carcinoma in Japan: consensus-based clinical practice guidelines proposed by the Japan Society of Hepatology (JSH) 2010 updated version. *Dig Dis*. 2011;29(3):339–364. doi:10.1159/000327577
- Liu CY, Chen KF, Chen PJ. Treatment of liver cancer. *Cold Spring Harb Perspect Med*. 2015;5:a21535. doi:10.1101/cshperspect.a021535
- Galle PR, Forner A, Llovet JM. EASL clinical practice guidelines: management of hepatocellular carcinoma. *J Hepatol*. 2018;69(1):182–236. doi:10.1016/j.jhep.2018.03.019
- Xie DY, Ren ZG, Zhou J, Fan J, Gao Q. 2019 Chinese clinical guidelines for the management of hepatocellular carcinoma: updates and insights. *Hepatobiliary Surg Nutr*. 2020;9(4):452–463. doi:10.21037/hbsn-20-480
- Reig M, Forner A, Rimola J, et al. BCLC strategy for prognosis prediction and treatment recommendation: the 2022 update. *J Hepatol*. 2022;76(3):681–693. doi:10.1016/j.jhep.2021.11.018
- Department of Medical Administration, National Health and Health Commission of the People's Republic of China. [Guidelines for diagnosis and treatment of primary liver cancer in China (2019 edition)]. *Zhonghua Gan Zang Bing Za Zhi*. 2020;28(2):112–128. Chinese. doi:10.3760/cma.j.issn.1007-3418.2020.02.004
- Huang A, Yang XR, Chung WY, Dennison AR, Zhou J. Targeted therapy for hepatocellular carcinoma. *Signal Transduct Target Ther*. 2020;5(1):146. doi:10.1038/s41392-020-00264-x
- Kudo M, Finn RS, Qin S, et al. Lenvatinib versus sorafenib in first-line treatment of patients with unresectable hepatocellular carcinoma: a randomised Phase 3 non-inferiority trial. *Lancet*. 2018;391(10126):1163–1173. doi:10.1016/S0140-6736(18)30207-1
- Finn RS, Qin S, Ikeda M, et al. Atezolizumab plus bevacizumab in unresectable hepatocellular carcinoma. *N Engl J Med*. 2020;382(20):1894–1905. doi:10.1056/NEJMoa1915745
- Galle PR, Finn RS, Qin S, et al. Patient-reported outcomes with atezolizumab plus bevacizumab versus sorafenib in patients with unresectable hepatocellular carcinoma (IMbrave150): an open-label, randomised, phase 3 trial. *Lancet Oncol*. 2021;22(7):991–1001. doi:10.1016/S1470-2045(21)00151-0
- Ren Z, Xu J, Bai Y, et al. Sintilimab plus a bevacizumab biosimilar (IBI305) versus sorafenib in unresectable hepatocellular carcinoma (ORIENT-32): a randomised, open-label, Phase 2–3 study. *Lancet Oncol*. 2021;22(7):977–990. doi:10.1016/S1470-2045(21)00252-7
- Shen L, Zhang Y, Guo Y, et al. 987P A phase Ib study of the PD-1 antagonist CS1003 plus lenvatinib (LEN) in Chinese patients (pts) with the first-line (1L) unresectable hepatocellular carcinoma (uHCC). *Ann Oncol*. 2020;31:S690–S691. doi:10.1016/j.annonc.2020.08.1103
- Bruix J, Qin S, Merle P, et al. Regorafenib for patients with hepatocellular carcinoma who progressed on sorafenib treatment (RESORCE): a randomised, double-blind, placebo-controlled, phase 3 trial. *Lancet*. 2017;389(10064):56–66. doi:10.1016/S0140-6736(16)32453-9
- Chau I, Peck-Radosavljevic M, Borg C, et al. Ramucirumab as second-line treatment in patients with advanced hepatocellular carcinoma following first-line therapy with sorafenib: patient-focused outcome results from the randomised Phase III REACH study. *Eur J Cancer*. 2017;81:17–25. doi:10.1016/j.ejca.2017.05.001
- Rizzo A, Ricci AD, Gadaleta-Caldarola G, Brandi G. First-line immune checkpoint inhibitor-based combinations in unresectable hepatocellular carcinoma: current management and future challenges. *Expert Rev Gastroenterol Hepatol*. 2021;15:1245–1251. doi:10.1080/17474124.2021.1973431
- Rizzo A, Ricci AD. PD-L1, TMB, and other potential predictors of response to immunotherapy for hepatocellular carcinoma: how can they assist drug clinical trials? *Expert Opin Investig Drugs*. 2022;31:415–423. doi:10.1080/13543784.2021.1972969
- Zhang EL, Zhang ZY, Li J, Huang ZY. Complete response to the sequential treatment with regorafenib followed by PD-1 inhibitor in a sorafenib-refractory hepatocellular carcinoma patient. *Onco Targets Ther*. 2020;13:12477–12487. doi:10.2147/OTT.S284092
- Harding JJ, Abu-Zeinah G, Chou JF, et al. Frequency, morbidity, and mortality of bone metastases in advanced hepatocellular carcinoma. *J Natl Compr Canc Netw*. 2018;16(1):50–58. doi:10.6004/jnccn.2017.7024
- Uchino K, Tateishi R, Shiina S, et al. Hepatocellular carcinoma with extrahepatic metastasis: clinical features and prognostic factors. *Cancer-Am Cancer Soc*. 2011;117(19):4475–4483.
- Zhang Y, Xu Y, Ma W, et al. The homogeneity and heterogeneity of occurrence, characteristics, and prognosis in hepatocellular carcinoma patients with synchronous and metachronous bone metastasis. *J Cancer*. 2022;13(2):393–400. doi:10.7150/jca.65308
- Han S, Zhang XH, Lv T, Han DH. Skull metastasis from the liver: case report and literature review. *World Neurosurg*. 2017;108:915–989. doi:10.1016/j.wneu.2017.08.104
- Fukushima M, Katagiri A, Mori T, Watanabe T, Katayama Y. [Case of skull metastasis from hepatocellular carcinoma at the site of skull fracture]. *No Shinkei Geka*. 2010;38(4):371–377. Japanese.
- Hanahan D, Weinberg RA. Hallmarks of cancer: the next generation. *Cell*. 2011;144(5):646–674. doi:10.1016/j.cell.2011.02.013

28. Huang Z, Chu L, Liang J, et al. H19 promotes HCC bone metastasis through reducing osteoprotegerin expression in a protein phosphatase 1 catalytic subunit Alpha/p38 mitogen-activated protein kinase-dependent manner and sponging microRNA 200b-3p. *Hepatology*. 2021;74(1):214–232. doi:10.1002/hep.31673
29. Hou R, Wang YW, Liang HF, et al. Animal and cellular models of hepatocellular carcinoma bone metastasis: establishment and characterisation. *J Cancer Res Clin Oncol*. 2015;141(11):1931–1943. doi:10.1007/s00432-015-1958-6
30. De Simone P, Carrai P, Morelli L, et al. Posttransplant hepatocellular carcinoma metastasis at a skull trauma site. *Transplantation*. 2005;80(9):1358–1359. doi:10.1097/01.tp.0000179155.90423.dc
31. Han L, Lin X, Yan Q, et al. PBLD inhibits angiogenesis via impeding VEGF/VEGFR2-mediated microenvironmental cross-talk between HCC cells and endothelial cells. *Oncogene*. 2022;41(13):1851–1865. doi:10.1038/s41388-022-02197-x
32. Qin S, Bi F, Gu S, et al. Donafenib versus sorafenib in first-line treatment of unresectable or metastatic hepatocellular carcinoma: a randomized, open-label, parallel-controlled Phase II-III trial. *J Clin Oncol*. 2021;39(27):3002–3011. doi:10.1200/JCO.21.00163
33. Meng X, Wu T, Hong Y, et al. Camrelizumab plus apatinib as second-line treatment for advanced oesophageal squamous cell carcinoma (CAP 02): a single-arm, open-label, phase 2 trial. *Lancet Gastroenterol Hepatol*. 2022;7(3):245–253. doi:10.1016/S2468-1253(21)00378-2
34. Cersosimo RJ. Systemic targeted and immunotherapy for advanced hepatocellular carcinoma. *Am J Health Syst Pharm*. 2021;78(3):187–202. doi:10.1093/ajhp/zxaa365
35. Bruix J, Raoul JL, Sherman M, et al. Efficacy and safety of sorafenib in patients with advanced hepatocellular carcinoma: subanalyses of a phase III trial. *J Hepatol*. 2012;57(4):821–829. doi:10.1016/j.jhep.2012.06.014
36. Llovet JM, Ricci S, Mazzaferro V, et al. Sorafenib in advanced hepatocellular carcinoma. *N Engl J Med*. 2008;359(4):378–390. doi:10.1056/NEJMoa0708857
37. Ozer M, George A, Goksu SY, George TJ, Sahin I. The role of immune checkpoint blockade in the hepatocellular carcinoma: a review of clinical trials. *Front Oncol*. 2021;11:801379. doi:10.3389/fonc.2021.801379
38. Postow MA, Sidlow R, Hellmann MD. Immune-related adverse events associated with immune checkpoint blockade. *N Engl J Med*. 2018;378(2):158–168. doi:10.1056/NEJMra1703481
39. Fukumura D, Kloepper J, Amoozgar Z, Duda DG, Jain RK. Enhancing cancer immunotherapy using antiangiogenics: opportunities and challenges. *Nat Rev Clin Oncol*. 2018;15(5):325–340. doi:10.1038/nrclinonc.2018.29
40. Sanders K, Thomas A, Isache C, Siddiqi A. A rare case of metastatic hepatocellular carcinoma masquerading as a forehead hematoma. *Case Rep Gastrointest Med*. 2020;2020:8842936.
41. Sadik KW, Dayoub H, Bonatti H. Superior sagittal sinus tumor eroding through the skull: an unfamiliar presentation of hepatocellular carcinoma and literature review. *Case Rep Surg*. 2019;2019:5945726. doi:10.1155/2019/5945726
42. Ferraz VR, Vitorino-Araujo JL, Sementilli L, Neto JF, Veiga JC. Lesion in scalp and skull as the first manifestation of hepatocellular carcinoma. *Case Rep Neurol Med*. 2016;2016:2897048. doi:10.1155/2016/2897048
43. Kim YS, Moon KS, Lee KH, et al. Spontaneous acute epidural hematoma developed due to skull metastasis of hepatocellular carcinoma: a case report and review of the literature. *Oncol Lett*. 2016;11(1):741–744. doi:10.3892/ol.2015.3947
44. Subasinghe D, Keppetiyagama CT, Sudasinghe H, Wadanamby S, Perera N, Sivaganesh S. Solitary scalp metastasis – a rare presentation of hepatocellular carcinoma. *Ann Surg Innov Res*. 2015;9:4. doi:10.1186/s13022-015-0013-2
45. Susheela SP, Revannasiddaiah S, Basavalingaiah AS, Madabhavi I. Painless lump over the forehead which turned painful: an unusual presentation of hepatocellular carcinoma. *BJR Case Rep*. 2015;1(2):20150033. doi:10.1259/bjrcr.20150033
46. Chye CL, Lin KH, Ou CH, Sun CK, Chang IW, Liang CL. Acute spontaneous subdural hematoma caused by skull metastasis of hepatocellular carcinoma: case report. *BMC Surg*. 2015;15:60. doi:10.1186/s12893-015-0045-x
47. Guo X, Yin J, Jiang Y. Solitary skull metastasis as the first symptom of hepatocellular carcinoma: case report and literature review. *Neuropsychiatr Dis Treat*. 2014;10:681–686. doi:10.2147/NDT.S58059
48. Azarpira N, Dehghanian A, Safarian A, Kazemi K. Case report of skull metastasis from hepatocellular carcinoma after a liver transplant. *Exp Clin Transplant*. 2014;12(3):265–268. doi:10.6002/ect.2013.0019
49. Turan I, Yapali S, Ozutemiz O, Karasu Z. Frontal skull metastasis extending through the scalp: initial sign of hepatocellular carcinoma recurrence 5 years after liver transplantation. *Transplantation*. 2013;95(3):e15–e16. doi:10.1097/TP.0b013e31827c650e
50. Brunetti AE, Popescu O, Silvestris N. Synchronous mandibular and giant parieto-occipital skull metastasis from hepatocellular carcinoma. *Clin Gastroenterol Hepatol*. 2013;11(2):xxvii. doi:10.1016/j.cgh.2012.08.028
51. Ermis F, Dursun M, Kurt R, Akyuz F. Skull metastasis from hepatocellular carcinoma with hepatitis C. *Ann Saudi Med*. 2012;32(3):321–322. doi:10.5144/0256-4947.2012.321
52. Goto T, Dohmen T, Miura K, et al. Skull metastasis from hepatocellular carcinoma with chronic hepatitis B. *World J Gastrointest Oncol*. 2010;2(3):165–168. doi:10.4251/wjgo.v2.i3.165
53. Woo KM, Kim BC, Cho KT, Kim EJ. Spontaneous epidural hematoma from skull base metastasis of hepatocellular carcinoma. *J Korean Neurosurg Soc*. 2010;47(6):461–463. doi:10.3340/jkns.2010.47.6.461
54. Kanai R, Kubota H, Terada T, Hata T, Tawaraya E, Fujii K. Spontaneous epidural hematoma due to skull metastasis of hepatocellular carcinoma. *J Clin Neurosci*. 2009;16(1):137–140. doi:10.1016/j.jocn.2008.02.020
55. Shim YS, Ahn JY, Cho JH, Lee KS. Solitary skull metastasis as initial manifestation of hepatocellular carcinoma. *World J Surg Oncol*. 2008;6:66. doi:10.1186/1477-7819-6-66
56. Hsu SY, Chang FL, Sheu MM, Tsai RK. Homonymous hemianopia caused by solitary skull metastasis of hepatocellular carcinoma. *J Neuroophthalmol*. 2008;28(1):51–54. doi:10.1097/WNO.0b013e3181675438
57. Hsieh CT, Sun JM, Tsai WC, Tsai TH, Chiang YH, Liu MY. Skull metastasis from hepatocellular carcinoma. *Acta Neurochir*. 2007;149(2):185–190. doi:10.1007/s00701-006-1071-3
58. Nam SW, Han JY, Kim JJ, et al. Spontaneous regression of a large hepatocellular carcinoma with skull metastasis. *J Gastroenterol Hepatol*. 2005;20(3):488–492. doi:10.1111/j.1440-1746.2005.03243.x
59. Jegou J, Perruzi P, Arav E, Pluot M, Jaussaud R, Remy G. Métastases mixtes cutanéο-osseuses révélatrices d'un carcinome hépatocellulaire [Cutaneous and bone metastases revealing hepatocarcinoma]. *Gastroenterol Clin Biol*. 2004;28(8–9):804–806. French. doi:10.1016/S0399-8320(04)95132-9

60. Chan CH, Trost N, McKelvie P, Rophael JA, Murphy MA. Unusual case of skull metastasis from hepatocellular carcinoma. *Anz J Surg.* 2004;74(8):710–713. doi:10.1111/j.1445-1433.2004.02961.x
61. Torres M, Alvarez R, Lopez D, Tito L. Hepatocellular carcinoma skull metastasis with both extradural and subcutaneous extension. *J Hepatol.* 2002;36(4):569. doi:10.1016/S0168-8278(02)00033-8
62. Hayashi K, Matsuo T, Kurihara M, Daikoku M, Kitange G, Shibata S. Skull metastasis of hepatocellular carcinoma associated with acute epidural hematoma: a case report. *Surg Neurol.* 2000;53(4):379–382. doi:10.1016/S0090-3019(00)00208-1
63. Nakagawa Y, Yoshino E, Suzuki K, Tatebe A, Andachi H. Spontaneous epidural hematoma from a hepatocellular carcinoma metastasis to the skull – case report. *Neurol Med Chir.* 1992;32(5):300–302. doi:10.2176/nmc.32.300

OncoTargets and Therapy

Dovepress

Publish your work in this journal

OncoTargets and Therapy is an international, peer-reviewed, open access journal focusing on the pathological basis of all cancers, potential targets for therapy and treatment protocols employed to improve the management of cancer patients. The journal also focuses on the impact of management programs and new therapeutic agents and protocols on patient perspectives such as quality of life, adherence and satisfaction. The manuscript management system is completely online and includes a very quick and fair peer-review system, which is all easy to use. Visit <http://www.dovepress.com/testimonials.php> to read real quotes from published authors.

Submit your manuscript here: <https://www.dovepress.com/oncotargets-and-therapy-journal>