

Progressive familial intrahepatic cholestasis: diagnosis, management, and treatment

Mithat Gunaydin¹
Asudan Tugce Bozkurter
Cil²

¹Avicenna Hospital, Department of Pediatric Surgery, Istanbul, Turkey;

²Medicana International Samsun Hospital, Department of Pediatric Surgery, Samsun, Turkey

Abstract: Progressive familial intrahepatic cholestasis (PFIC) is a group of autosomal recessive cholestatic liver diseases which are subgrouped according to the genetic defect, clinical presentation, laboratory findings and liver histology. Progressive liver fibrosis, cirrhosis, and end stage liver disease (ESLD) may eventually develop. PFIC was first described in Amish descendants of Jacob Byler, therefore it was originally called Byler disease. But it can be seen anywhere on the globe. This review summarizes the main features of the subtypes of the disease and discusses the current available diagnosis, conservative and surgical therapeutic options.

Keywords: intrahepatic cholestasis, jaundice, biliary diversion.

Introduction

Impaired production and excretion of bile results in cholestatic liver disease, where biliary substances cannot be eliminated from the liver and thus reenter the circulation. This results in the deposition of bilirubin pigments in the tissues as skin, sclerae, mucous membranes and so on, which overall is called jaundice.¹

Pruritus is the most obvious and the most unbearable symptom in cholestasis. In the patients, pruritus is probably induced by the stimulation of nonmyelinated subepidermal free nerve ends because of increased serum bile acids.²

Progressive familial intrahepatic cholestasis (PFIC) is a heterogeneous group of liver disorders of autosomal recessive inheritance, characterized by an early onset of cholestasis (usually during infancy) with pruritus and malabsorption, which rapidly progresses and ends up as liver failure.^{3,4} PFIC appears equally in both genders.

PFICs are responsible for about 10–15% of children with cholestatic liver diseases. PFIC-1 and 2 are rare diseases with an estimated incidence of 1:50–100,000. The total number of cases from the two subtypes reported in the literature is less than 200. PFIC-3 subtype is even rarer with a reported case number of less than 20.^{5,6}

PFIC cases are more often observed in some cultures where consanguineous marriages are more popular. They were first described in Amish descendants of Jacob Byler, therefore it was originally called Byler disease. But they can be seen anywhere on the globe. So the name has been superseded by PFIC.⁷

General approaches to PFIC

PFICs are subgrouped according to the genetic defect, clinical presentation, laboratory findings, and liver histology. The disease has been classified into three subgroups. All the three types of PFIC are caused by defects in bile secretion from hepatocyte



Correspondence: Mithat Gunaydin
Avicenna Hospital, Department of Pediatric Surgery, No:2 Esenler, Avicenna Hastanesi Atisalani cad.307. Sok, Istanbul, Turkey
Tel +90 533 773 6566
Email mithatgunaydin@yahoo.com

to canaliculi. In PFIC-1 and PFIC-2, bile acid secretion is depleted, while in PFIC-3, bile phospholipid secretion is impaired.^{3,8,9}

All subtypes are shown in the Tables 1–4. The PFIC subgroups will be closely reviewed at the end of the article.

Diagnosis

Diagnosis is made through a detailed history, physical examination, laboratory tests, radiologic or histological evaluations if needed.

Biliary atresia, infections, hormones, drugs, parenteral nutrition, extrahepatic obstruction due to common bile duct stones or choledochal cysts, sclerosing cholangitis, hypothyroidism and panhypopituitarism, metabolic disorders as tyrosinemia type I, galactosemia, inborn errors of bile acid metabolism, alpha-1-antitrypsin deficiency, cystic fibrosis, benign recurrent intrahepatic cholestasis (BRIC), intrahepatic cholestasis of pregnancy (ICP), Alagille syndrome, and Neonatal intrahepatic cholestasis caused by citrin deficiency (NICCD) may also cause neonatal cholestasis and should be included in differential diagnosis of PFICs.^{5,10–13}

History

In a patient with abnormal liver function tests, obtaining a detailed history is critical. It should include age of onset of jaundice, age of onset of abnormal liver function tests, pattern of abnormal liver function tests either hepatocellular or cholestatic, any infections, medication, feeding, bowel movements, stool color, urine color and the family history as well. Cholestasis should be considered in a baby with irritability, pruritus, cutaneous mutilation, scratching, jaundice, watery diarrhea, steatorrhea and failure to thrive.^{1,3,9}

Physical examination

Cholestatic liver diseases have a wide spectrum of presentation from isolated abnormalities in liver function tests to liver failure. Patients with PFIC can further present with jaundice, pruritus, splenomegaly, hepatomegaly, and altered anthropometrics (Figure 1).^{1,3,9}

Pruritus is induced by the stimulation of nonmyelinated subepidermal free nerve ends related with the increased serum bile acids and is the most prominent and distressing symptom.¹⁰

PFIC-1 patients may also present with short height, growth retardation, deafness, diarrhea, pancreatitis, increased sweat electrolyte concentration, hepatic steatosis and epistaxis despite bleeding diathesis. Secondary vitamin K deficiency related with fat malabsorption and inadequate dietary intake, may predispose to hemorrhagic disease of the newborn (HDN) and late HDN (seen in infants aged 1 week to 6 months) may be associated with serious and life-threatening intracranial hemorrhage.¹⁴ PFIC-2 may directly refer with a malignancy. PFIC-3 patients are likely to present with cirrhosis in late childhood and young adulthood.

Clinical presentation, liver biochemistry, radiological and histological evaluations all help to diagnose PFIC and help to distinguish the subtype.

Laboratory evaluation

Liver function tests, serum bile acids and imaging studies help to rule out the cause of liver disease. Since PFIC is a rare disease, all other more common liver diseases and biliary diseases such as biliary atresia, Alagille syndrome, alpha-1 antitrypsin deficiency, cystic fibrosis, sclerosing cholangitis, and biliary obstruction shall be excluded first.

Table 2 Laboratory findings in PFIC subtypes. (N= normal, H= high/elevated, L= low/depleted)

	PFIC type 1	PFIC type 2	PFIC type 3
Serum GGT	N	N	H
Serum direct bilirubin	H	H	H
Serum bile acids	H(++)	H(+++)	H(+)
Serum ALP	H	H	H
Serum ALT	H	H	H
Biliary phospholipids	N	N	L
Serum 5'-nucleotidase	H	H	H
Serum AFP	N	H	N

Abbreviations: PFIC, progressive familial intrahepatic cholestasis; AFP, alphafetoprotein; ALP, alkaline phosphatase; ALT, alanine aminotransferase; GGT, gamma glutamyl transferase.

Table 1 Genetic features of PFIC subtypes

Disease	Byler disease (PFIC 1)	SPGP/BSEP deficiency (PFIC 2)	MDR3 deficiency (PFIC 3)
Chromosome	18q21-q22	2q24	7q21
Gene	FIC1 (ATP8B1)	BSEP (ABCB11)	PGY3 (ABCB4, MDR 3)
Gene function	FIC1 translocates phospholipids from outer to inner canalicular membrane	Bile salt export pump	Phosphatidylcholine transport into bile

Abbreviations: ABCB11, ATP Binding Cassette Subfamily B Member 11; ABCB4 (PGY3), ATP binding cassette subfamily B member 4; BSEP, bile salt export pump; FIC1, familial intrahepatic cholestasis; MDR3, multidrug resistance Class III; PFIC, progressive familial intrahepatic cholestasis.

Table 3 Clinical features of PFIC subtypes

	PFIC type 1	PFIC type 2	PFIC type 3
Age of onset	Early infancy	Early infancy	Later in childhood or young adulthood
Extrahepatic manifestations	Watery diarrhea Pancreatitis Sensorineural hearing loss	Uncommon	None
Pruritus	Severe	Very severe	Moderate
Cholesterol stone formation	Absent	Increased	Increased
Progression of PFIC subtypes	Liver cirrhosis and rapid progression to ESLD Patients do not have increased risk for development of liver tumors.	Progression even more quickly to end-stage liver disease, require liver transplantation during the first decade of life. Risk of development of liver tumors are high.	Insidious Risk of development of liver tumors are mildly increased.

Abbreviations: ESLD, end-stage liver disease; PFIC, progressive familial intrahepatic cholestasis.

Table 4 Liver biopsy, electron microscopy features and treatment modalities for PFIC subtypes

	PFIC type 1	PFIC type 2	PFIC type 3
Histology	Intracanalicular cholestasis, bile duct proliferation at the late phase	Bile duct proliferation at the late phase, lobular and portal fibrosis	Extensive bile duct proliferation and periportal fibrosis
Bile on electronmicroscopy	Granular called "Byler bile"	Amorphous or filamentous	—
Therapy	UDCA biliary diversion liver transplantation	UDCA biliary diversion liver transplantation	UDCA liver transplantation

Abbreviations: PFIC, progressive familial intrahepatic cholestasis; UDCA, ursodeoxycholic acid.

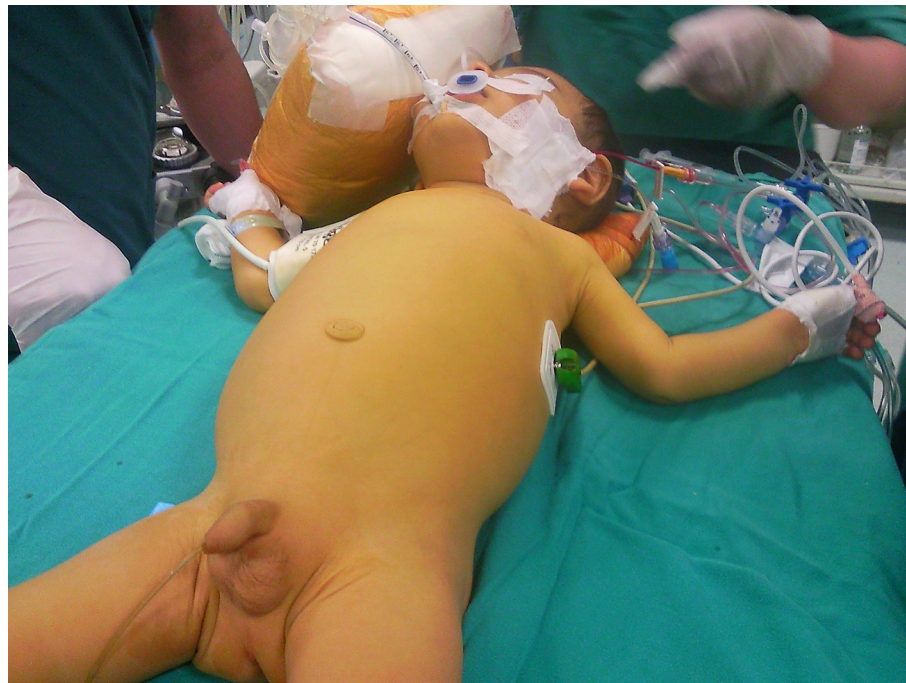

**Figure 1** An infant with PFIC, jaundice and scratching marks.

While evaluating a jaundiced infant, the initial step is measuring the serum total (TB) and direct bilirubin. In PFICs, laboratory abnormalities include increased serum alkaline phosphatase (ALP), variable elevation of bilirubin,

decreased/increased gamma-glutamyltransferase (GGT) and increased bile acids, serum copper, ceruloplasmin, cholesterol and lipoprotein X. Accompanying tests shall include alanine aminotransferase (ALT), aspartate aminotransferase

(AST), prothrombin time (PT), international normalized ratio (INR), serum 5'-Nucleotidase, glucose and albumin. When TB is elevated, a direct/conjugated ratio greater than 1.0 mg/dL (17 mmol/L) is considered abnormal.^{1,9}

Patients with PFIC-1 and PFIC-2 have normal GGT levels, while patients with PFIC-3 have increased GGT levels. All 3 subtypes of PFIC have increased serum bile acid levels.

Radiologic studies

In cholestasis patients, ultrasound (US) comes first in radiologic studies. Magnetic Resonance Cholangiopancreatography (MRCP) contributes in excluding extrahepatic biliary obstruction and sclerosing cholangitis. The use of hepatic scintigraphy is under evaluation.^{9,15}

Liver biopsy

A liver biopsy may help in the diagnosis of PFIC. But, assessment of liver biopsy specimens is not adequate in the differential diagnosis. Typical pattern of laboratory findings in serum contribute for diagnosis, especially low to normal level of gamma glutamyl transferase (GGT), absent lipoprotein X, low cholesterol level, and high levels of bile acids.

At a liver biopsy, canalicular cholestasis can be seen in PFIC-1 and PFIC-2 with more fibrosis and a giant cell hepatitis in PFIC-2 subtype. PFIC-3 specimens usually show proliferation of the bile ducts and fibrosis. The defective bile salt export pump protein (BSEP) in PFIC-2 and the multidrug resistance three protein (MDR3) in PFIC-3 can be stained and the subtype can be named.^{7,9}

Immunohistochemistry studies of liver biopsy specimen may be useful in the diagnosis. BSEP antibodies for PFIC2 and MDR3 antibodies for PFIC3 are available. But, there is no standardized antibodies for PFIC-1. Absent or decreased hepatic canalicular expression of these antibodies may be diagnostic for PFIC2 and PFIC3.¹⁶

Electronmicroscopy (EM)

Evaluation of the composition of bile may also support diagnosis of PFIC. Bile salt concentration is low in PFIC-1 and PFIC-2 and phospholipid level is low in the bile in PFIC-3.

On light microscopy and transmission electron microscopy of liver tissues of PFIC-1 patients have coarsely granular bile. While canalicular dilatation, microvilli loss, abnormal mitochondrial internal structure, and varying intracanalicular accumulation of finely granular, rather amorphous or finely filamentous bile is seen in PFIC-2 patients.

Genetic testing

Genetic testing can further confirm the diagnosis of PFIC in the vast of patients. Deletion/duplication analysis, sequence analysis of the coding region, targeted variant analysis can be performed. Targeted next-generation sequencing (NGS) has successfully been used for molecular genetic diagnosis in subjects with neonatal/infantile intrahepatic cholestasis.¹⁷

Treatment

Treatment includes medical and surgical approaches. Diets, medications, and vitamins are used for medical treatment and external or internal biliary diversions are applied for surgical treatment.^{17,18} Surgical approaches have an important role in the relief of symptoms such as pruritus and prevention of development of cirrhosis of the liver. Details of the treatment approaches are discussed below.

Diet

Dietary fat is mainly provided as medium chain triglycerides. The fat-soluble vitamin supplements (A, D, E and K) are administered to ensure proper absorption. Calcium intake and adequate exposure to sunlight are also essential.

The patients can also benefit from cold tubs, local steroids and moisturizers, antihistaminics and sedatives as for pruritus. Phototherapy and plasmapheresis are other conservative options.^{18,19}

Drug treatment

Drug therapy is the first line of treatment in all PFIC patients. The purpose of medical treatment in cholestasis and its complications can be summarized as follows; enhancing the bile flow and inhibiting the accumulation of metabolites in the liver (choleresis), treatment of toxic effects of bile reentering the systemic circulation, avoiding the malabsorption of fat and fat soluble vitamins, preventing acute and chronic malnutrition and ensuring continuity of growth.

In the treatment of PFIC, general treatment principles of cholestasis are followed and infant formulas enriched with medium-chain triglycerides, fat-soluble vitamins, antihistamines, etc, are used.

Drug treatment aims to relieve pruritus which is the most distressing symptom in PFIC, to slow the disease progression, to improve the nutritional status, to correct vitamin deficiencies and to treat the complications of advanced liver disease like ascites and variceal bleeding. However, medical treatment often fails and surgical alternatives and liver transplantation might be necessary.²⁰

Ursodeoxycholic acid (UDCA)

UDCA is the initial treatment for all PFIC subtypes. Some reports suppose, at a dose of 10–30 mg/kg per day, it dissolves cholestasis and is successful in the treatment. It is a nontoxic hydrophilic bile acid and thought to reverse the potential hepatotoxicity of the accumulating endogenous bile acids. It regulates bile acid distribution, reduces the amount of cholesterol in the bile, and provides mitochondrial integrity. It has choleric, immunomodulatory, antioxidant, antiapoptotic and cytoprotective effects.

UDCA is effective in two thirds of patients with PFIC-3 with *ABCB4* alterations. In one third, where mutations resulted in no expression of the MDR3 protein, patients are usually non-responders to UDCA therapy. Progression of disease and insufficient symptom relief may necessitate further intervention.

Cholestyramine

Cholestyramine is an oral bile acid binding resin used to resolve pruritus. It forms nonabsorbable micelles with the bile acids in the intestines and prevents bile acids from entering the enterohepatic cycle. Cholestyramine should be taken at least 1 hour before or 4–6 hours after meals, 1–4 gr/day. This drug induces liver enzyme activity and increases bilirubin excretion. In patients with reduced serum bilirubin levels, pruritus also regresses.

Rifampicin

Rifampicin acts by upregulating detoxification enzymes and export pumps through farnesoid X receptor (FXR) dependent mechanisms. Rifampicin indirectly induces hydroxylation of bile salts which are further glucuronidated and excreted in urine. It also induces conjugation and excretion of bilirubin through uridine diphosphate (UDP)-glucuronosyl transferase.¹⁹ It is used 5–10 mg/kg/day.

Phenobarbital

Phenobarbital, is used to induce CYP/CYP450 system in the treatment of newborn hyperbilirubinemia and chronic cholestasis with low bilirubin levels at a dose of 3–10 mg/kg/day.

4-phenylbutyrate

Hasegawa et al²¹ evaluated the therapeutic potency of 4-phenylbutyrate in three patients with PFIC1 and observed that at a dosage of 350 or 500 mg/kg/day per orally significantly relieved the intractable itch. Naoi et al²² evaluated the effect of 4-phenylbutyrate in one patient with PFIC-2 and concluded that in patients with decreased cell-surface expression of BSEP among PFIC-2s, 4-phenylbutyrate (4PB) therapy

has partially restored BSEP expression at the canalicular membrane, significantly improved liver tests and pruritus at a dosage of 500 mg/kg/day.

Other drugs

Antihistaminic agents, opiate antagonists, ondansetron, steroids, propofol, and carbamazepine are part of the other medical therapy options.

Nasobiliary drainage

Nasobiliary drainage is the non-surgical, temporary diversion of bile through an endoscopically introduced nasobiliary drain. The risk of pancreatitis should not be ignored.

Surgical management

Intractable pruritus despite medical treatment, growth failure and nutritional deficiencies necessitate surgery. Pruritus is assessed according to the Whittington scale. The severity of pruritus is important in the decision to proceed with surgery. There is epidermal bleeding at grade four according to this scale.

Biliary diversion procedures aim to interrupt the enterohepatic recirculation of bile salts via an anastomosis of the biliary tract to the intestines (internal drainages) or to the skin (external diversions). Thus, accumulating excess serum bile salts decrease, biliary acid composition changes, pruritus regresses, progression to cirrhosis delays. Partial biliary diversions have been used successfully in many patients with PFIC-1 and 2, who do not respond to medical therapy and are as yet not candidates for liver transplant.²³

Diversions help to improve liver functions, growth, liver histology, reduce progression of fibrosis and extend the time interval before liver transplantation in the majority of patients with PFIC-1 and 2.

If the patients have not developed cirrhosis at the time of surgery, the results are even more satisfying, therefore biliary diversions should be offered early before development of cirrhosis.

Partial external biliary diversions (PEBD)

The PEBD procedure, once described by Whittington et al,²⁴ involves use of a 10–15 cm jejunal conduit between the fundus of the gallbladder and abdominal skin where a permanent stoma is created. Diversion of bile interrupts the enterohepatic circulation of bile salts, diminishes subsequent reuptake and decreases the pool of bile salts.^{24–29}

PEBD has gained popularity over the last few years. So far other modifications of the conduit between gall bladder and skin have been defined as the use of a button of gall

bladder wall (cholecystostomy), appendix (cholecystoappendicostomy) or ileum (cholecystoileostomy). Cholecystostomy may seem practical but maintaining an adequately watertight stoma is challenging and this technique has a high risk of cholangitis.

PEBD is used extensively as the first line surgery in PFIC-1 and 2 patients. Many retrospective review reports of individual centers state that pruritus has been relieved, liver chemistry and liver function tests, serum lipid levels and growth are improved in most patients.^{29,30}

Many studies have outlined regression of histological abnormalities in the liver after PEBD and Arnell et al²⁹ made a further outcome analysis of pre- and postoperative histological findings showing that improvements in clinical condition and biochemical indices of hepatobiliary injury after PEBD are followed by improvements in histological cholestasis and fibrosis.

PEBD may postpone or preclude liver transplantation in patients with PFIC but may fail in advanced stages of the disease and patients may be directed to transplantation.

Stoma prolapse is the main surgical complication in PEBD. The need for stoma revision, postoperative cholangitis and dehydration are among the disadvantages of external drainage techniques.

Partial internal biliary drainages (PIBD)

In partial internal biliary drainages, there is no external fistula/stoma but instead a jejunal, ileal or appendix conduit between gallbladder and colon (called cholecystojejunocolic, cholecystoileocolic, cholecystoappendicocolic anastomosis, respectively) or anastomosis between gall bladder and anti-reflux loop of colon (cholecystocolocolic anastomosis) is made either via open surgery or by laparoscopy.^{31–35}

This technique is rather new and has limited follow-up long-term feedbacks. But reports all agree that regardless of the preferred internal drainage technique and postoperative liver functions, pruritus regressed significantly in all patients. Rectal bleeding may be due to irritation of bile acids in the first postoperative days. The risk of colon cancer due to bile acids is not yet known.

Ileal exclusion/bypass (IE)

In ileal bypass technique, an ileocolonic anastomosis is made by bypassing the distal 15% of small intestine and interrupting the enterohepatic circulation of bile salts via decreasing the reuptake of bile components. It can be used in patients with previous cholecystectomy and aims to avoid an external stoma and related complications. The disadvantage is that

ileal adaptation occurs in time and symptoms recur in the majority of patients by the end of first year.³⁶

Liver transplantation (LT)

Progressive familial intrahepatic cholestasis is among the five most common indications for orthotopic liver transplantation in children. When medical treatment or biliary diversions fail to enable relief of symptoms or end-stage liver disease (ESLD) develops, liver transplantation is considered. LT improves cholestasis and related symptoms in most patients, irrespective of the PFIC subtype and patients generally have good prognosis. Transplants from heterozygous parents are successful.^{37–40}

Since PFIC type 1 is a multiorgan disease, extrahepatic manifestations such as diarrhea may persist despite LT and recurrent graft steatosis may occur in PFIC-1 patients. PEBD may be indicated to relieve these symptoms. Cholestiramin may also help in the treatment of posttransplantation diarrhea. Total internal biliary diversion during liver transplantation for these patients seems a reasonable alternative that may prevent recurrent graft steatosis following LT for PFIC type 1.

Post transplantation recurrence has been observed in up to 8% of patients with PFIC-2, due to formation of autoantibodies against BSEP. These patients can be treated with a diverse immunosuppressive therapy, plasmapheresis or immunoadsorption or with rituximab.

LT is advocated as the first therapeutic option for children with PFIC in some centers even in children without severe fibrosis or cirrhosis. But although it has an increasing success rate, LT still carries significant morbidity and mortality risks besides the complications as graft rejection, graft steatosis and disease recurrence and there is still need for lifelong immunosuppression.

Novel therapies

The apical sodium-dependent bile acid transporters take up almost all of the bile acids from the intestine, prevent their fecal loss and thus sustain the enterohepatic circulation of bile acids. Thus, the pharmacological inhibition of bile acid uptake transporters does have benefits. In a human phase I trial, ASBT inhibitors reduced the total serum bile acids with increased fecal bile acid excretion.^{41–47}

Since FXR activation and increased production of the FGF19 hormone reduces endogenous bile acid synthesis, protects hepatocytes from bile acid toxicity and promotes secretion of bile acids, together with apical sodium-dependent bile acid transporter (ASBT) inhibitors, FXR agonists and

FGF19 mimetics represent the most promising anticholestatic strategies and are being tested in several clinical trials.⁴⁴

FXR agonists have been successfully tested in animal models of cholestasis but dyslipidemia frequency rose among cholestatic patients.

Overexpression of FGF19 in mice has also been associated with HCC development. So a non-tumorigenic FGF19-like peptide has recently been designed to eliminate this negation.⁴⁷ But further studies are still required for effective treatment in the management of PFIC.

Being less invasive and repeatable, hepatocyte transplantation might be an alternative to liver transplantation. Since the donor hepatocytes are limited here, alternative cell sources are being investigated as hepatocytes generated by transdifferentiation or induced pluripotent stem cells (iPSCs) derived hepatocyte-like cells.^{48,49}

PFICs subtypes

The disease has been classified into three subtypes. All the three types of PFIC are caused by defects in bile secretion from hepatocyte to canaliculi. PFIC types 1 and 2 have been reported in all races. PFIC3 has been seen in Western European, White, and North African Arabic populations.

PFIC-1 patients may present with short height, growth retardation, deafness, diarrhea, pancreatitis, increased sweat electrolyte concentration, hepatic steatosis and epistaxis despite bleeding diathesis while PFIC-2 may directly refer with a malignancy. PFIC-3 patients are likely to present with cirrhosis in late childhood and young adulthood.

Clinical presentation, liver biochemistry, radiological and histological evaluations all help to diagnose PFIC and help to distinguish the subtype.

PFIC type 1 (Byler Disease)

PFIC-1 occurs due to a mutation of the assumed aminophospholipid transporter *FIC1/ATP8B1* gene on chromosome 18 resulting in impaired hepatocellular bile salt secretion.^{50,51} It starts during infantile period with episodes of cholestasis (average onset of 3 months of age) and leads to liver cirrhosis and rapidly progresses to ESLD requiring liver transplantation. It was defined as Byler's disease by Clayton et al⁷ in 1969.

Patients usually present with elevated alkaline phosphatase and serum primary bile acids (in particular chenodeoxycholic acid) while serum gamma-glutamyltransferase (GGT) activity is not elevated. Serum cholesterol levels are usually normal.

The mutated gene encoding for the protein FIC1, not only affects the protein expression in the liver but also in

the pancreas, small intestine, urinary bladder, stomach, and prostate. That is why patients have extrahepatic manifestations, such as diarrhea, malabsorption, pancreatitis, short height, an increased sweat electrolyte concentration, and hepatic steatosis.

Benign recurrent intrahepatic cholestasis (BRIC-1, also known as *Summerskill syndrome*) is a milder form of PFIC-1 which is also related with *FIC1* gene mutation, where recurrent episodes of cholestasis occur but not necessarily leading to liver cirrhosis. However there are rare reported BRIC-1 cases progressing into PFIC-1. Since *FIC1* gene is widely expressed in extrahepatic tissues, both diseases have manifestations such as diarrhea, pancreatitis, bile acid malabsorption and nephrolithiasis.

PFIC type 2 (Byler Syndrome)

PFIC-2 occurs due to a mutation of the major canalicular *BSEP* gene on chromosome 2 (*BSEP/ABCB11*).⁵² Expression of this gene is limited to liver. Therefore although the clinical course of PFIC-2 is similar to that for PFIC-1, extrahepatic manifestations are absent.

PFIC2 frequently presents as nonspecific giant cell hepatitis at a few months of age with recurrent or chronic jaundice which is undistinguishable from idiopathic neonatal giant cell hepatitis. But it usually progresses even more quickly to ESLD than PFIC-1. Patients require liver transplantation during the first decade of life.

Hepatocellular carcinoma or cholangiocarcinoma may develop in the first year of life. Therefore right after diagnosis, prompt screening for malignancies is very important. This patients must follow with alpha-fetoprotein levels and hepatic ultrasound.

As in PFIC-1, serum bile acids, bilirubin and transaminases with a marked increase in ALT level to more than five times normal but GGT levels are low. PFIC-2 also has a lighter variant called Benign intrahepatic recurrent cholestasis-2 (BRIC-2) where the course of the disease is more moderate. Also, other missense mutations of the *ABCB11* gene, as can be proved by genetic testing, may follow a milder course not necessitating typical treatment for PFIC2.

PFIC type 3

PFIC-3 occurs due to a mutation of adenosine triphosphate-binding cassette, subfamily B, member 4 (*ABCB4*) gene encoding for the multidrug resistance class III (MDR3) protein related with the bile phospholipid export pump.⁵³

Bile phospholipids are required for the formation of mixed micelles with bile acids and cholesterol. They protect

the bile duct epithelium from the detergent properties of bile acids. The bile flow is not impaired itself but impaired bile phospholipid excretion results in bile duct damage. The unmiscible form bile acid monomers are toxic to cholangiocytes and hepatocytes. These patients may present with progressive cholestasis and cirrhosis later in childhood or young adulthood. Pruritus and short stature may be less apparent but variceal bleeding and portal hypertension are common in PFIC-3 patients.

New subtypes

Tight junction protein two gene (chromosome 9) has recently been associated with PFIC as a new subtype, PFIC-4. *TJP2* codes for a protein involved in the organization of epithelial and endothelial intercellular junctions that separate bile from plasma in the liver.

Furthermore, a fifth subtype of PFIC with *farnesoid X receptor* (FXR) mutations is distinguished.

During fasting, bile acids are stored in the gallbladder and they are secreted into the small intestine postprandially to participate in digestion. Then they are reabsorbed through the portal circulation into the liver to be recycled and just 5% of them are newly synthesized in the liver daily to sustain a proper bile acid pool in the organism. The farnesoid X receptor (FXR), which is a nuclear receptor and a product of *NR1H4* gene, balances the production and circulation of bile acids. It is presented as the master regulator of bile acid homeostasis. FXR also provides protection against hepatocarcinogenesis.

Genetic studies have revealed that defects in FXR pathway account for different clinical types of cholestatic liver diseases, such as intrahepatic cholestasis of pregnancy (ICP), drug-induced cholestasis (DIC) or PFIC.

Gomez-Ospina et al⁵⁴ presented evidence for *NR1H4* mutations resulting in complete absence of BSEP expression in the bile canaliculi and leading to cholestasis. It is also an autosomal recessive disorder characterized with an onset of intralobular cholestasis and severe vitamin K-independent coagulopathy in the neonatal period. It is rapidly progressive, leading to liver failure and death unless liver transplantation is performed. Here, serum GGT levels is low-to-normal and serum alpha-fetoprotein is elevated.

Discussion

PFIC is one of the most distressing cholestatic liver diseases of childhood resulting in cirrhosis and end stage liver disease. Pruritus associated with the accumulation of excessive bile acids, is the most disturbing symptom. There is a variety

of medical therapeutics having limited benefits. And there are some surgical options defined having positive effects on symptoms and liver histology. The surgical technique preference depends on the gastrointestinal anatomy of the patient and the surgeon's preference and experience.

Since relief from symptoms is not sustained in an acute manner, the disposable percutaneous transhepatic biliary drainage catheters are not suitable for this disease group.

External diversion techniques include a stoma, thus have stoma-related complications.

Internal drainage techniques avoid a stoma. They have lower complication rates and provide a better quality of life. But since they are rather new, they have limited long-term outcome reports.

In a study comparing the inferior long-term outcome of ileal bypass to PEBD reported recurrence of symptoms in 50% of the patients which was probably related to the re-absorption of bile acids over time. The large amounts of bile salts entering the colon induce choleric diarrhea and rectal bleeding – a potential complication of PIBD – which can be treated with oral cholestyramine.

Diversions are shown to be more successful if performed at the early stages of the disease. Uncontrolled pruritus despite diversions or advanced liver disease may finally indicate liver transplantation. So if a prior alternative surgery will be performed, the least challenging procedure should be chosen.

Living-donor transplantation is reported to be safe and effective.⁵⁵ Nevertheless, since liver transplantation still has significant morbidity and mortality rates, protocols to identify those patients early and to follow up properly are mandatory.

The knowledge on the biological role of bile acids in metabolic pathways is still evolving. Thus, novel pharmaceuticals affecting bile acid circulation/metabolism are also promising for PFIC patients.

Finally, the diagnosis and treatment of patients with PFIC are difficult. They may result in ESLD if not diagnosed before the development of cirrhosis and hepatic fibrosis. Therefore, cholestasis should be considered as a whole and the differential diagnosis should promptly be made. The treatment strategy must be planned before hepatic fibrosis and cirrhosis develop. External or internal biliary diversion and liver transplantation approaches should be performed in selected cases. Early diagnosis and biliary diversions may prevent significant morbidity and mortality from ESLD.

Disclosure

The authors report no conflicts of interest in this work.

References

- Fawaz R, Baumann U, Ekong U, et al. Guideline for the evaluation of cholestatic jaundice in infants: Joint Recommendations of the North American Society for Pediatric Gastroenterology, Hepatology, and Nutrition and the European Society for Pediatric Gastroenterology, Hepatology, and Nutrition. *J Pediatr Gastroenterol Nutr*. 2017;64(1):154–168.
- Ghent CN, Bloomer JR, Klatskin G. Elevations in skin tissue levels of bile acids in human cholestasis: relation to serum levels and to pruritus. *Gastroenterology*. 1977;73(5):1125–1130.
- Davit-Spraul A, Gonzales E, Baussan C, Jacquemin E. Progressive familial intrahepatic cholestasis. *Orphanet J Rare Dis*. 2009; 4:1–12.
- Wagner M, Zollner G, Trauner M. New molecular insights into the mechanisms of cholestasis. *J Hepatol*. 2009;51(3):565–580.
- Jaquimene E. Progressive familial intrahepatic cholestasis. *Clin Res Hepatol Gastroenterol*. 2012;36(Suppl 1):S26–S35.
- Bull LN, Carlton VE, Stricker NL, et al. Genetic and morphological findings in progressive familial intrahepatic cholestasis (Byler disease [PFIC-1] and Byler syndrome): evidence for heterogeneity. *Hepatology*. 1997;26(1):155–164.
- Clayton RJ, Iber FL, Ruebner BH, Mckusick VA. Byler disease. Fatal familial intrahepatic cholestasis in an Amish kindred. *Am J Dis Child*. 1969;117(1):112–124.
- van der Woerd WL, Houwen RH, van de Graaf SF. Current and future therapies for inherited cholestatic liver diseases. *World J Gastroenterol*. 2017;23(5):763–775.
- Srivastava A. Progressive familial intrahepatic cholestasis. *J Clin Exp Hepatol*. 2014;4(1):25–36.
- Oude Elferink RP, Kremer AE, Martens JJ, Beuers UH. The molecular mechanism of cholestatic pruritus. *Dig Dis*. 2011;29(1):66–71.
- Zollner G, Trauner M. Mechanisms of cholestasis. *Clin Liver Dis*. 2008;12(1):1–26.
- Gong Z, Xu WJ, Tian GL, Zhang T, Lv Z. Neonatal intrahepatic cholestasis caused by citrin deficiency differentiated from biliary atresia. *Eur J Pediatr Surg*. 2016;26(3):255–259.
- Poupon R. Intrahepatic cholestasis of pregnancy: from bedside to bench to bedside. *Liver Int*. 2005;25(3):467–468.
- Per H, Arslan D, Gümüüş H, Coskun A, Kumandaş S. Intracranial hemorrhages and late hemorrhagic disease associated cholestatic liver disease. *Neurol Sci*. 2013;34(1):51–56.
- Arnell H, Fischler B, Bergdahl S, et al. Hepatobiliary scintigraphy during cholestatic and noncholestatic periods in patients with progressive familial intrahepatic cholestasis after partial external biliary diversion. *J Pediatr Surg*. 2011;46(3):467–472.
- Evason K, Bove KE, Finegold MJ, et al. Morphologic findings in progressive familial intrahepatic cholestasis 2 (PFIC2): correlation with genetic and immunohistochemical studies. *Am J Surg Pathol*. 2011;35(5):687–696.
- Togawa T, Sugiura T, Ito K, et al. Molecular genetic dissection and neonatal/infantile intrahepatic cholestasis using targeted next-generation sequencing. *J Pediatr*. 2016;171:171–177.
- Feranchak AP, Ramirez RO, Sokal RJ. Medical and nutritional management of cholestasis. In: Suchy FJ, Sokol RJ, Balistreri WF, editors. *Liver Disease in Children*. 2nd ed. Philadelphia, PA: Lippincott Williams and Wilkins; 2001:195–238.
- van Dijk R, Kremer AE, Smit W, et al. Characterization and treatment of persistent hepatocellular secretory failure. *Liver Int*. 2015;35(4):1478–1488.
- Jacquemin E, de Vree JM, Cresteil D, et al. The wide spectrum of multidrug resistance 3 deficiency: from neonatal cholestasis to cirrhosis of adulthood. *Gastroenterology*. 2001;120(6):1448–1458.
- Hasegawa Y, Hayashi H, Naoi S, et al. Intractable itch relieved by 4-phenylbutyrate therapy in patients with progressive familial intrahepatic cholestasis type 1. *Orphanet J Rare Dis*. 2014;9:89.
- Naoi S, Hayashi H, Inoue T, et al. Improved liver function and relieved pruritus after 4-phenylbutyrate therapy in a patient with progressive familial intrahepatic cholestasis type 2. *J Pediatr*. 2014;164(5): 1219–1227.
- Wang KS, Tiao G, Bass LM. Childhood Liver Disease Research Network (ChiLDReN). Analysis of surgical interruption of the enterohepatic circulation as a treatment for pediatric cholestasis. *Hepatology*. 2017;65(5):1645–1654.
- Whittington PF, Whittington GL. Partial external diversion of bile for the treatment of intractable pruritus associated with intrahepatic cholestasis. *Gastroenterology*. 1988;95(1):130–136.
- Gunaydin M, Tander B, Demirel D, et al. Different techniques for biliary diversion in progressive familial intrahepatic cholestasis. *J Pediatr Surg*. 2016;51(3):386–389.
- Cies JJ, Giamalis JN. Treatment of cholestatic pruritus in children. *Am J Health Syst Pharm*. 2007;64(11):1157–1162.
- Schukfeh N, Metzelder ML, Petersen C, et al. Normalization of serum bile acids after partial external biliary diversion indicates an excellent long-term outcome in children with progressive familial intrahepatic cholestasis. *J Pediatr Surg*. 2012;47(3):501–505.
- Yang H, Porte RJ, Verkade HJ, de Langen ZJ, Hulscher JB. Partial external biliary diversion in children with progressive familial intrahepatic cholestasis and Alagille disease. *J Pediatr Gastroenterol Nutr*. 2009;49(2):216–221.
- Arnell H, Papadogiannakis N, Zemack H, et al. Follow-up in children with progressive familial intrahepatic cholestasis after partial external biliary diversion. *J Pediatr Gastroenterol Nutr*. 2010;51(4):494–499.
- Halaweish I, Chwals WJ. Long-term outcome after partial external biliary diversion for progressive familial intrahepatic cholestasis. *J Pediatr Surg*. 2010;45(5):934–937.
- Ramachandran P, Shanmugam NP, Sinani SA, et al. Outcome of partial internal biliary diversion for intractable pruritus in children with cholestatic liver disease. *Pediatr Surg Int*. 2014;30(10):1045–1049.
- Diao M, Li L, Zhang JS, Ye M, Cheng W. Laparoscopic cholecystocolostomy: a novel surgical approach for the treatment of progressive familial intrahepatic cholestasis. *Ann Surg*. 2013;258(6):1028–1033.
- Mousavi SA, Karami H. Partial internal biliary diversion in progressive familial intrahepatic cholestasis: introduction of a new approach. *Hepat Mon*. 2014;14(3):e13549.
- Mochizuki K, Obatake M, Takatsuki M, et al. Partial internal biliary diversion for patients with progressive familial intrahepatic cholestasis type 1. *Pediatr Surg Int*. 2012;28(1):51–54.
- Kaliciński PJ, Ismail H, Jankowska I, et al. Surgical treatment of progressive familial intrahepatic cholestasis: comparison of partial external biliary diversion and ileal bypass. *Eur J Pediatr Surg*. 2003;13(5):307–311.
- Mali VP, Fukuda A, Shigeta T, et al. Total internal biliary diversion during liver transplantation for type 1 progressive familial intrahepatic cholestasis: a novel approach. *Pediatr Transplant*. 2016;20(7):981–986.
- Keitel V, Burdelski M, Vojnisek Z, et al. De novo bile salt transporter antibodies as a possible cause of recurrent graft failure after liver transplantation: a novel mechanism of cholestasis. *Hepatology*. 2009;50(2):510–517.
- Englert C, Grabhorn E, Richter A, et al. Liver transplantation in children with progressive familial intrahepatic cholestasis. *Transplantation*. 2007;84(10):1361–1363.
- Siebold L, Dick AA, Thompson R, et al. Recurrent low gamma-glutamyl transpeptidase cholestasis following liver transplantation for bile salt export pump (BSEP) disease (posttransplant recurrent BSEP disease). *Liver Transpl*. 2010;16(7):856–863.
- Kubitz R, Dröge C, Kluge S, et al. Autoimmune BSEP disease: disease recurrence after liver transplantation for progressive familial intrahepatic cholestasis. *Clin Rev Allergy Immunol*. 2015;48(2-3):273–284.
- Baghdasaryan A, Fuchs CD, Österreicher CH, et al. Inhibition of intestinal bile acid absorption improves cholestatic liver and bile duct injury in a mouse model of sclerosing cholangitis. *J Hepatol*. 2016;64(3):674–681.

42. Stapelbroek JM, van Erpecum KJ, Klomp LW, Houwen RH. Liver disease associated with canalicular transport defects: current and future therapies. *J Hepatol.* 2010;52(2):258–271.
43. Miethke AG, Zhang W, Simmons J, et al. Pharmacological inhibition of apical sodium-dependent bile acid transporter changes bile composition and blocks progression of sclerosing cholangitis in multidrug resistance 2 knockout mice. *Hepatology.* 2016;63(2):512–523.
44. Cariello M, Piccinin E, Garcia-Irigoyen O. Nuclear Receptor FXR, bile acids and liver damage: introducing the progressive familial intrahepatic cholestasis with FXR mutations. *Biochim Biophys Acta.* 2017;S0925–S4439(17):30334–30344.
45. Pellicciari R, Fiorucci S, Camaioni E, et al. 6 α -ethyl-cheno-deoxycholic acid (6-ECDC), a potent and selective FXR agonist endowed with anticholestatic activity. *J Med Chem.* 2002;45(17):3569–3572.
46. Hegade VS, Speight RA, Etherington RE, Jones DE. Novel bile acid therapeutics for the treatment of chronic liver diseases. *Therap Adv Gastroenterol.* 2016;9(3):376–391.
47. Zhou M, Wang X, Phung V, et al. Separating tumorigenicity from bile acid regulatory activity for endocrine hormone FGF19. *Cancer Res.* 2014;74(12):3306–3316.
48. Mitry RR, Hughes RD, Dhawan A. Hepatocyte transplantation. *J Clin Exp Hepatol.* 2011;1(2):109–114.
49. Takebe T, Sekine K, Enomura M, et al. Vascularized and functional human liver from an iPSC-derived organ bud transplant. *Nature.* 2013;499(7459):481–484.
50. Jansen PL, Müller M, Sturm E. Genes and cholestasis. *Hepatology.* 2001;34(6):1067–1074.
51. Bull LN, van Eijk MJ, Pawlikowska L, et al. A gene encoding a P-type ATPase mutated in two forms of hereditary cholestasis. *Nat Genet.* 1998;18(3):219–224.
52. Strautnieks SS, Bull LN, Knisely AS, et al. A gene encoding a liver-specific ABC transporter is mutated in progressive familial intrahepatic cholestasis. *Nat Genet.* 1998;20(3):233–238.
53. Deleuze JF, Jacquemin E, Dubuisson C, et al. Defect of multidrug-resistance 3 gene expression in a subtype of progressive familial intrahepatic cholestasis. *Hepatology.* 1996;23(4):904–908.
54. Gomez-Ospina N, Potter CJ, Xiao R, et al. Mutations in the nuclear bile acid receptor FXR cause progressive familial intrahepatic cholestasis. *Nat Commun.* 2016;7:10713.
55. Cutillo L, Najimi M, Smets F, et al. Safety of living-related liver transplantation for progressive familial intrahepatic cholestasis. *Pediatr Transplant.* 2006;10(5):570–574.

Hepatic Medicine: Evidence and Research

Publish your work in this journal

Hepatic Medicine: Evidence and Research is an international, peer-reviewed, open access journal covering all aspects of adult and pediatric hepatology in the clinic and laboratory including the following topics: Pathology, pathophysiology of hepatic disease; Investigation and treatment of hepatic disease; Pharmacology of drugs used for the treatment

of hepatic disease. Issues of patient safety and quality of care will also be considered. The manuscript management system is completely online and includes a very quick and fair peer-review system, which is all easy to use. Visit <http://www.dovepress.com/testimonials.php> to read real quotes from published authors.

Submit your manuscript here: <https://www.dovepress.com/hepatic-medicine-evidence-and-research-journal>

Dovepress