

Ceritinib for an anaplastic lymphoma kinase rearrangement-positive patient previously treated with alectinib with poor performance status

This article was published in the following Dove Press journal:
OncoTargets and Therapy

Rui Kitadai
Yusuke Okuma
Shoko Kawai

Department of Thoracic Oncology
and Respiratory Medicine, Tokyo
Metropolitan Cancer and Infectious
Diseases Center Komagome Hospital,
Bunkyo, Tokyo 113-8677, Japan

Abstract: *ALK* inhibitors are promising for treating *ALK* rearrangement non-small-cell lung cancer (NSCLC), but secondary mutations of *ALK* can sometimes inhibit their effectiveness. A 54-year-old woman with lung adenocarcinoma harboring *ALK* rearrangement previously treated with first-line alectinib and second-line cisplatin/pemetrexed showed poor performance status (PS) with rapid progression. She was treated with ceritinib as salvage treatment, upon which tumor shrinkage was demonstrated on CT and her PS gradually improved. The best supportive care is recommended for patients with advanced NSCLC with poor PS due to lower treatment efficacy and more toxicities than those with good PS. In this case, rapid progression led to a poor PS; however, ceritinib achieved a breakthrough in this case. The optimal treatment sequence and key drugs in *ALK*-positive NSCLC remain controversial.

Keywords: anaplastic lymphoma kinase, non-small-cell lung cancer, ceritinib, alectinib, poor performance status

Introduction

Anaplastic lymphoma kinase (ALK)-positive non-small-cell lung cancer (NSCLC) constitutes 3%–7% of cases of nonsquamous NSCLC,^{1,2} for which the standard care of tyrosine kinase inhibitors (TKIs) has been established.³ *ALK* inhibitors show promising biological and clinical activity, with a response rate of 60% and progression-free survival (PFS) of 10 months for crizotinib, which is the first-generation *ALK* inhibitor.^{4,5} Among the second-generation *ALK*-TKI, alectinib⁶ has also demonstrated superiority in PFS compared with crizotinib for patients with *ALK*-positive advanced NSCLC; moreover, ceritinib⁷ is superior to platinum-doublet chemotherapy in terms of PFS. Both second-generation *ALK* inhibitors also demonstrated responses after the acquisition of resistance to crizotinib.^{8,9} As a result, first-line alectinib is considered as the standard of care³ with regard to survival and toxicities. The clinical evidences after the acquisition of resistance to alectinib are few as previously stated, but only a Phase II trial of a small cohort with resistance to alectinib has been performed.¹⁰

The European Society for Medical Oncology recommends only the best supportive care for patients with advanced NSCLC and poor performance status (PS)¹¹ because of the associated lower treatment efficacy and more toxicities than those with good PS.^{12–14} However, some study reports that targeted therapy show efficacy to patients with poor PS. In a Phase II study of the EGFR inhibitor gefitinib for EGFR mutation-positive NSCLC patients with poor PS, it was suggested that gefitinib was also clinically active and patients with PS ranging 3–4 showed an improvement in

Correspondence: Yusuke Okuma
Department of Thoracic Oncology
and Respiratory Medicine, Tokyo
Metropolitan Cancer and Infectious
Diseases Center Komagome Hospital,
3-18-22 Honkomagome, Bunkyo, Tokyo
113-8677, Japan
Tel +81 3 3823 2101
Email y-okuma@cick.jp

PS scores of 0–1 after treatment in nearly 70% of cases.¹⁵ These patients produce a “Lazarus response” when treated with first-line gefitinib.¹⁶ In patients with advanced NSCLC and EGFR mutation, the median PFS was slightly shorter and the median survival time was much shorter in those with poor PS than in those with good PS. For the ALK inhibitors, a small Phase II study for poor PS also demonstrated positive results in anticipating good responses.¹⁷ However, no case reports of ceritinib-treated patients previously treated with alectinib, with poor PS, have been published.

We describe the case of a patient with poor PS successfully treated with ceritinib who had been treated with first-line alectinib and second-line platinum-doublet chemotherapy. The patient had approached an end-of-life setting, but had a dramatic response to ceritinib.

Case

A 57-year-old Japanese woman whose Eastern Cooperative Oncology Group (ECOG) PS was 3, with *ALK*-positive advanced NSCLC with abdominal lymph node (fluorescence in situ hybridization-positive, ALK iScore 3 by iAEP immunohistochemistry) and pleural effusion had been treated with first-line alectinib at a dose of 600 mg daily for 9 months at Tokyo Metropolitan Komagome Hospital. CT scan demonstrated primary tumor in right lower lobe, 70 mm in diameter, several mediastinal and abdominal lymph node metastases, and plural effusion. Programmed death-ligand 1 expression was 90% using the 22C3 antibody. After 4 months, she achieved partial response and her PS improved to ECOG-PS 1; however, CT scan 8 months after introducing alectinib revealed growth of primary tumor and mediastinal lymph node. In the second line, two cycles of cisplatin (75 mg/m², day 1, every 3 weeks) and pemetrexed (500 mg/m², day 1, every 3 weeks) demonstrated a partial response evaluated by

thorax–pelvis CT scan every 2 months; however, upon the completion of four cycles of cisplatin and pemetrexed, rapid progression occurred. CT scan showed growth of primary sites and abdominal lymph node, increase of plural effusion, and emerge of pleural dissemination. Prior to the third line of chemotherapy, the patient was weakened with the ECOG-PS 3 because of anorexia, dyspnea, dysphagia, and cachexia (Figure 1). The pleural effusion was negative for malignancy, and she underwent a blood transfusion for grade 3 anemia (Common Terminology Criteria for Adverse Events Version (CTCAE) version 4.0) due to chronic disorder.

The patient was treated with 600 mg of ceritinib (Zykadia®) under the support of oral ramosetron for the first 5 days and 10 mg of olanzapine daily before sleep. In a few weeks, pleural effusion was gradually reduced and PS was improved. A tumor response was obtained. Grade 2 diarrhea and anorexia (CTCAE version 4.0) were exhibited for a week but were manageable with supportive care. The patient was discharged and seen on an outpatient basis. Her PS improved to ECOG-PS 2; however, she discontinued ceritinib at 6 weeks because of grade 3 increased amylase and grade 2 dysgeusia. Abdominal metastatic lymph node also decreased in size and was assessed as showing partial response according to the Response Evaluation Criteria in Solid Tumors (RECIST version 1.1) for at least 2 months (Figure 2A–D).

Discussion

We report a dramatic response to ceritinib in a patient with poor PS previously treated with alectinib. The prognosis of patients having *ALK*-positive NSCLC has improved in a decade, and the median survival time is over 5 years in advanced stages.¹⁸ Over the past years, several generations of ALK inhibitors have been developed and approved by Food and Drug Administration (FDA) including second-generation

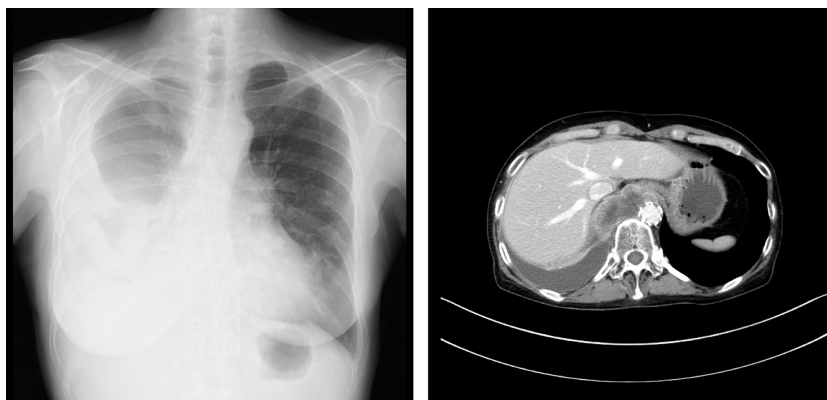

Figure 1 Chest X-ray and CT scan before treatment with ceritinib.

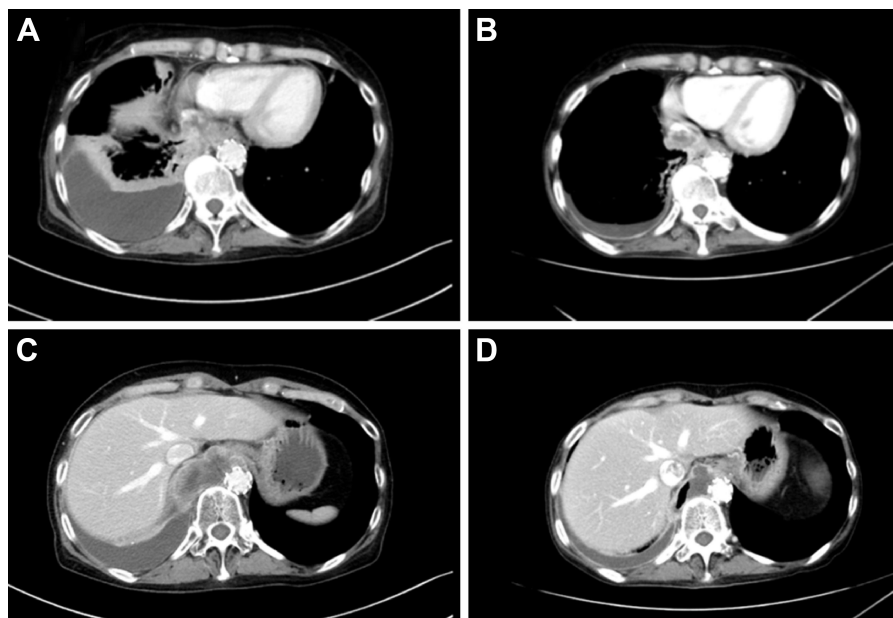

Figure 2 CT scan before introducing ceritinib (A, C), and 6 weeks after treating with ceritinib (B, D). Reduction of the primary tumor and plural effusion was revealed after the treatment.

(ceritinib, alectinib, and brigatinib), and third-generation inhibitors (lorlatinib). Alectinib consistently showed better effectiveness and lower toxicities than other ALK-TKI in global and Japanese Phase III studies.^{6,19} Several types of resistance to ALK-TKIs have been reported, including those involving secondary mutation of *ALK*²⁰ and activation of other cell proliferation pathways.^{21,22}

In the current case, the selection of treatment was difficult. Considering the poor PS, the best supportive care is the standard of care. Considering targeted therapy, ceritinib is the most promising option, although no data on the effects of *ALK* mutation on such treatment are available. In the ASCEND-9 study in Japanese patients, previously treated with alectinib having *ALK*-positive NSCLC,¹⁰ the response rate of ceritinib was 25% (95% CI: 8.7%–49.1%) and the median duration of exposure was 3.7 months (range: 0.4–15.1). These Phase II trial results are not extremely promising, but better than those for single-agent cytotoxic chemotherapy. However, we should note the differences from EGFR-TKI and ALK-TKI in previously reported trial data.^{15,17} The response rate is insufficient to improve the PS. There is a need to more precisely predict the effectiveness of ALK inhibitors among patients having *ALK* secondary mutations. Preclinical data have shown that ceritinib is active against mutations that are resistant to alectinib in ASCEND-9.⁹ Regarding the key drugs for secondary resistance associated with *ALK* mutations, ALK-TKI for *ALK*^{L1196M} have demonstrated activity in vitro²³ and in clinical practice.²⁴ This case might have secondary *ALK* mutations

such as V1180L or I1171T because ceritinib showed effect after acquiring alectinib resistance.²⁵ However, patients sometimes do not receive benefit, as revealed by tumor sampling and examination by next-generation sequencing. Blood monitoring for *ALK* mutations has been considered,²⁶ but no examination system has been established, in view of limitations regarding the sensitivity and cost. In one study, it was also reported that 44% of post-second-generation ALK-TKI biopsies were negative for *ALK* mutations, which may suggest an alternative mechanism of resistance including upregulated bypass signaling or the involvement of epithelial–mesenchymal transition.²⁷ Numerous examples of bypass signaling activation have been discovered such as *EGFR*, *KRAS*, and insulin-like growth factor 1 (IGF-1R).²⁸ In this case, IGF-1R activation could be the reason for the effect of ceritinib after using alectinib because ceritinib is known to inhibit IGF-1R and ROS1. Moreover, we could assume that ROS1 activation might be related to alectinib resistance as one of the bypass signaling because ceritinib has clinical activity in patients with ROS1-rearranged NSCLC.²⁹ In EGFR, osimertinib against T790M detected in tumors or blood samples is the only good model for precision oncology.³⁰ In ASCEND-9,⁹ grade 3/4 toxicities were reported in 70% of patients, including 20% with diarrhea and 5% with nausea, with 15% discontinuing the study. Many studies repeatedly demonstrated increased toxicities among the patients with poor PS. Therefore, decreasing the dose may thus be acceptable for such patients with poor PS. Currently, the revised

recommended dose is 450 mg/day, whereas previously it was 750 mg/day under fasted conditions.

This case has the limitation stated previously in the precision oncology era. It should be determined whether the future treatment strategy for *ALK*-positive NSCLC should be based on *ALK* mutation monitoring to precisely select *ALK* inhibitors. However, as in the present case, it is sometimes necessary to decide on the appropriate chemotherapy empirically because we currently have insufficient time to wait for the results of a rebiopsy and *ALK* mutations. This situation should be improved when third-generation *ALK* inhibitors including brigatinib and lorlatinib become available.³¹ In addition, an improvement in PS makes them candidates for subsequent cytotoxic chemotherapy for longer survival.

Conclusion

We report a patient with *ALK*-positive NSCLC who had previously been treated with first-line alectinib. Rapid progression led to a poor PS; however, ceritinib here achieved a breakthrough in the clinical situation with a dramatic response, despite the poor PS. There remains controversy about the treatment sequence and key drugs in *ALK*-positive NSCLC.

Acknowledgment

We thank Enago (<https://www.enago.jp/>) for the English language review.

Disclosure

Dr YO report grants, personal fees from Chugai Pharmaceutical Co. during the conduct of the study; personal fees from AstraZeneca, Japan; personal fees, nonfinancial support from Boehringer Ingelheim, Japan; personal fees from Chugai Pharmaceutical Co., outside the submitted work; and Drs RK and SK report no conflicts of interest in this work.

References

- Soda M, Choi YL, Enomoto M, et al. Identification of the transforming EML4-*ALK* fusion gene in non-small-cell lung cancer. *Nature*. 2007; 448(7153):561–566.
- Shaw AT, Yeap BY, Mino-Kenudson M, et al. Clinical features and outcome of patients with non-small-cell lung cancer who harbor EML4-*ALK*. *J Clin Oncol*. 2009;27(26):4247–4253.
- National Comprehensive Cancer Network. *Non Small Cell Lung Cancer (version 7)*; 2015. Available from: <https://www2.tri-kobe.org/nccn/guideline/lung/english/nonsmall.pdf>. Accessed September 2, 2018.
- Solomon BJ, Mok T, Kim DW, et al; PROFILE 1014 Investigators. First-line crizotinib versus chemotherapy in *ALK*-positive lung cancer. *N Engl J Med*. 2014;371(23):2167–2177.
- Shaw AT, Kim DW, Nakagawa K, et al. Crizotinib versus chemotherapy in advanced *ALK*-positive lung cancer. *N Engl J Med*. 2013; 368(25):2385–2394.
- Peters S, Camidge DR, Shaw AT, et al; ALEX Trial Investigators. Alectinib versus crizotinib in untreated *ALK*-positive non-small-cell lung cancer. *N Engl J Med*. 2017;377(9):829–838.
- Soria JC, Tan DSW, Chiari R, et al. First-line ceritinib versus platinum-based chemotherapy in advanced *ALK*-rearranged non-small-cell lung cancer (ASCEND-4): a randomised, open-label, phase 3 study. *Lancet*. 2017;389(10072):917–929.
- Gadgeel SM, Gandhi L, Riely GJ, et al. Safety and activity of alectinib against systemic disease and brain metastases in patients with crizotinib-resistant *ALK*-rearranged non-small-cell lung cancer (AF-002JG): results from the dose-finding portion of a phase 1/2 study. *Lancet Oncol*. 2014;15(10):1119–1128.
- Shaw AT, Kim DW, Mehra R, et al. Ceritinib in *ALK*-rearranged non-small-cell lung cancer. *N Engl J Med*. 2014;370(13):1189–1197.
- Hida T, Seto T, Horinouchi H, et al. Phase II study of ceritinib in alectinib-pretreated patients with anaplastic lymphoma kinase-rearranged metastatic non-small-cell lung cancer in Japan: ASCEND-9. *Cancer Sci*. 2018;109(9):2863–2872.
- Planchard D, Popat S, Kerr K, et al; ESMO Guidelines Committee. Metastatic non-small cell lung cancer: ESMO Clinical Practice Guidelines for diagnosis, treatment and follow-up. *Ann Oncol*. 2018;29(Supplement_4):iv192–iv237.
- Stanley KE. Prognostic factors for survival in patients with inoperable lung cancer. *J Natl Cancer Inst*. 1980;65(1):25–32.
- Pater JL, Loeb M. Nonanatomic prognostic factors in carcinoma of the lung: a multivariate analysis. *Cancer*. 1982;50(2):326–331.
- Langer C, Lilenbaum R. Role of chemotherapy in patients with poor performance status and advanced non-small cell lung cancer. *Semin Oncol*. 2004;31(6 Suppl 11):8–15.
- Inoue A, Kobayashi K, Usui K, et al; North East Japan Gefitinib Study Group. First-line gefitinib for patients with advanced non-small-cell lung cancer harboring epidermal growth factor receptor mutations without indication for chemotherapy. *J Clin Oncol*. 2009;27(9):1394–1400.
- Langer CJ. The “Lazarus response” in treatment-naïve, poor performance status patients with non-small-cell lung cancer and epidermal growth factor receptor mutation. *J Clin Oncol*. 2009;27(9):1350–1354.
- Iwama E, Goto Y, Murakami H, et al. Alectinib for patients with *ALK* rearrangement-positive non-small cell lung cancer and a poor performance status (Lung Oncology Group in Kyushu 1401). *J Thorac Oncol*. 2017;12(7):1161–1166.
- Solomon BJ, Kim DW, Wu YL, et al. Final overall survival analysis from a study comparing first-line crizotinib versus chemotherapy in *ALK*-mutation-positive non-small-cell lung cancer. *J Clin Oncol*. 2018; 36(22):2251–2258.
- Hida T, Nokihara H, Kondo M, et al. Alectinib versus crizotinib in patients with *ALK*-positive non-small-cell lung cancer (J-ALEX): an open-label, randomised phase 3 trial. *Lancet*. 2017;390(10089):29–39.
- Choi YL, Soda M, Yamashita Y, et al; *ALK* Lung Cancer Study Group. EML4-*ALK* mutations in lung cancer that confer resistance to *ALK* inhibitors. *N Engl J Med*. 2010;363(18):1734–1739.
- Lennerz JK, Kwak EL, Ackerman A, et al. MET amplification identifies a small and aggressive subgroup of esophagogastric adenocarcinoma with evidence of responsiveness to crizotinib. *J Clin Oncol*. 2011; 29(36):4803–4810.
- Yamada T, Takeuchi S, Nakade J, et al. Paracrine receptor activation by microenvironment triggers bypass survival signals and *ALK* inhibitor resistance in EML4-*ALK* lung cancer cells. *Clin Cancer Res*. 2012; 18(13):3592–3602.
- Friboulet L, Li N, Katayama R, et al. The *ALK* inhibitor ceritinib overcomes crizotinib resistance in non-small cell lung cancer. *Cancer Discov*. 2014;4(6):662–673.
- Makuuchi Y, Hayashi H, Haratani K, et al. A case of *ALK*-rearranged non-small cell lung cancer that responded to ceritinib after development of resistance to alectinib. *Oncotarget*. 2018;9(33):23315–23319.
- Isozaki H, Takigawa N, Kiura K. Mechanisms of acquired resistance to *ALK* inhibitors and the rationale for treating *ALK*-positive lung cancer. *Cancers (Basel)*. 2015;7(2):763–783.

26. Hofman P. ALK status assessment with liquid biopsies of lung cancer patients. *Cancers (Basel)*. 2017;9(8):E106.
27. Gainor JF, Dardaei L, Yoda S, et al. Molecular mechanisms of resistance to first- and second-generation ALK inhibitors in ALK-rearranged lung cancer. *Cancer Discov*. 2016;6(10):1118–1133.
28. Lin JJ, Riely GJ, Shaw AT. Targeting ALK: precision medicine takes on drug resistance. *Cancer Discov*. 2017;7(2):137–155.
29. Lim SM, Kim HR, Lee JS, et al. Open-label, multicenter, phase II study of ceritinib in patients with non-small-cell lung cancer harboring ROS1 rearrangement. *J Clin Oncol*. 2017;35(23):2613–2618.
30. Oxnard GR, Thress KS, Alden RS, et al. Association between plasma genotyping and outcomes of treatment with osimertinib (AZD9291) in advanced non-small-cell lung cancer. *J Clin Oncol*. 2016;34(28):3375–3382.
31. Awad MM, Shaw AT. ALK inhibitors in non-small cell lung cancer: crizotinib and beyond. *Clin Adv Hematol Oncol*. 2014;12(7):429–439.

OncoTargets and Therapy

Publish your work in this journal

OncoTargets and Therapy is an international, peer-reviewed, open access journal focusing on the pathological basis of all cancers, potential targets for therapy and treatment protocols employed to improve the management of cancer patients. The journal also focuses on the impact of management programs and new therapeutic agents and protocols on

Submit your manuscript here: <http://www.dovepress.com/oncotargets-and-therapy-journal>

patient perspectives such as quality of life, adherence and satisfaction. The manuscript management system is completely online and includes a very quick and fair peer-review system, which is all easy to use. Visit <http://www.dovepress.com/testimonials.php> to read real quotes from published authors.

Dovepress