

Widespread choroidal thickening and abnormal midperipheral fundus autofluorescence characterize exudative age-related macular degeneration with choroidal vascular hyperpermeability

Yoko Nomura
Hidenori Takahashi
Xue Tan
Ryo Obata
Yasuo Yanagi

Department of Ophthalmology,
Graduate School of Medicine and
Faculty of Medicine, The University
of Tokyo, Tokyo, Japan

Purpose: To investigate the clinical findings that characterize exudative age-related macular degeneration (AMD) with choroidal vascular hyperpermeability (CVH).

Design: Retrospective comparative study.

Participants: Forty-eight consecutive patients attending the outpatient clinic of Tokyo University Hospital between May 2013 and July 2013.

Methods: The presence or absence of CVH was determined with indocyanine green angiography performed at the latest visit. When CVH was observed, the eye was categorized as CVH(+) AMD, otherwise it was categorized as CVH(−) AMD. Using high-penetration optical coherence tomography, we measured choroidal thickness at the fovea and at four midperipheral areas (mean choroidal thickness at points on 6- and 9-papilla diameter circles superior, inferior, temporal, and nasal to the fovea). Ultrawide field retinal imaging was used to investigate abnormalities in midperipheral fundus autofluorescence (FAF). Choroidal thickness and the proportion of FAF abnormalities were compared between the CVH(+) AMD and CVH(−) AMD eyes and between eyes with polypoidal choroidal vasculopathy and typical AMD. Multiple regression analysis was used to control for treatment history and other characteristics.

Results: CVH was observed in 17 cases. Choroidal thickness was higher in the CVH(+) AMD eyes than in the CVH(−) AMD eyes at the fovea (325 μ m versus 229 μ m, respectively; $P=0.0010$, t -test), superior point (277 μ m versus 215 μ m, respectively; $P=0.0021$, t -test), inferior point (225 μ m versus 161 μ m, respectively; $P=0.0002$, t -test), and nasal point (202 μ m versus 165 μ m, respectively; $P=0.042$, t -test). The significance was maintained after controlling for possible confounders. The choroid was thicker at the fovea and at the inferior point in polypoidal choroidal vasculopathy than in typical AMD. The rate of midperipheral FAF abnormality was significantly higher in the CVH(+) AMD eyes than in the CVH(−) AMD eyes (82% versus 48%, respectively; $P=0.031$).

Conclusion: AMD with CVH is associated with widespread choroidal thickening and peripheral FAF abnormalities.

Keywords: age-related macular degeneration, hyperpermeability, choroidal thickness, autofluorescence, high-penetration optical coherence tomography

Correspondence: Yoko Nomura;
Yasuo Yanagi
Department of Ophthalmology,
Graduate School of Medicine and Faculty
of Medicine, The University of Tokyo,
7-3-1 Hongo, Bunkyo-ku, Tokyo,
113-8655, Japan
Email nomurayoko-tyk@umin.ac.jp;
yanagi-tyk@umin.ac.jp

Introduction

Choroidal vascular hyperpermeability (CVH), characterized by multifocal choroidal hyperfluorescence on indocyanine green angiography (ICGA), was first described in central serous chorioretinopathy (CSC),^{1–5} and it has also been reported in eyes with polypoidal choroidal vasculopathy (PCV).⁶ Since these first reports two decades ago,

PCV with CVH has been actively investigated.^{7–10} In patients with PCV, the subfoveal choroid is thicker in eyes with CVH than in those without.^{8,9} Some investigators have associated CVH with inferior outcomes after intravitreal ranibizumab (IVR) or bevacizumab treatment for PCV,^{9,10} but CVH is not unique to CSC and PCV. A previous study showed that even in typical age-related macular degeneration (tAMD) in Japan, the subfoveal choroid was significantly thicker in eyes with CVH than in those without.⁸ Additionally, a more recent study from Japan examined the characteristics of eyes with choroidal neovascularization (CNV) accompanied by CVH, and reported that type 1 CNV (located beneath the retinal pigment epithelium [RPE]) was more frequent than previously thought, although type 2 CNV (present between the sensory retina and RPE)¹¹ and polypoidal lesions were also observed.¹² The study also showed that the genetic background of patients with CVH was different from that previously reported in age-related macular degeneration (AMD) patients, and it was rather similar to that of the general population, suggesting that exudative AMD with CVH is different from that without CVH. However, no other clinical evidence has reported exudative AMD with CVH as a distinct clinical entity.

Against this background, in this study, we employed multimodal imaging using recently developed devices to clarify the characteristics of patients with exudative AMD with CVH. First, we used high-penetration optical coherence tomography (HP-OCT) and examined choroidal thickness over a wide area in patients with AMD with or without CVH. Second, we used wide-field retinal imaging to investigate the association between midperipheral fundus autofluorescence (FAF) abnormalities and CVH in eyes with exudative AMD.

Methods

Subjects

Among consecutive patients with exudative AMD who visited the outpatient macular clinic of the University of Tokyo Hospital (Tokyo, Japan) between May 2013 and July 2013, eyes with a previous history of laser photocoagulation, vitrectomy, or with other pathological conditions such as diabetic retinopathy were excluded. Only those patients with a definite diagnosis of exudative AMD based on fluorescein angiography and ICGA were included in the analysis. Both fluorescein angiography and ICGA were obtained as a part of routine practice for patients with a diagnosis of exudative AMD.

Institutional Review Board approval was obtained from the University of Tokyo for this retrospective study.

Diagnostic criteria

Patients with exudative AMD had been diagnosed by slit-lamp biomicroscopy, fluorescein angiography, and ICGA. ICGA was performed using a confocal scanning laser ophthalmoscope (HRA-2; Heidelberg Engineering, Inc., Heidelberg, Germany). After an intravenous dose of 25 mg of the dye in 2 mL of aqueous solvent, angiograms were obtained. A diagnosis of PCV was made if elevated orange–red lesions were observed during fundus examination, or if the polypoidal structure of the choroidal vessels with or without abnormal vascular networks was observed on ICGA.^{13–15} Two independent investigators judged cases in a blinded manner. For cases where their judgment differed, they re-examined the images together to reach a consensus.

Choroidal thickness

Choroidal thickness was examined with HP-OCT (DRI OCT-1 Atlantis; Topcon Corporation, Tokyo, Japan). A standardized protocol was used for image acquisition. Each patient underwent five examinations while gazing forward, upward, downward, right, and left. Images covering a 9×12 mm area were obtained following the three-dimensional raster scan protocol. An investigator blinded to the clinical diagnosis retrospectively analyzed the HP-OCT findings. Choroidal thickness was defined as the distance between Bruch's membrane and the chorioscleral border and was measured manually by one investigator (YN) at nine points: at the fovea; and at eight extrafoveal points on 6- and 9-papilla diameter circles superior, inferior, temporal, and nasal to the fovea (Figure 1). The mean choroidal thickness at the two points superior to the fovea was used as the thickness of the superior point, and thickness was likewise calculated for the inferior, temporal, and nasal points.

Midperipheral fundus autofluorescence abnormalities

Imaging was performed using the Optos 200Tx ultrawide field retinal-imaging device (Optos plc, Dunfermline, UK). A standard acquisition protocol was used to obtain green-light (532 nm) FAF images. As previously described,¹⁶ FAF abnormalities were determined by the presence of any area of increased or decreased autofluorescence relative to the homogenous grayish-white background. “Midperipheral” was defined as the zone outside the circle with a 3-papilla diameter and inside the circle with a 9-papilla diameter around the fovea (Figure 1), and it was measured using software built in-house.

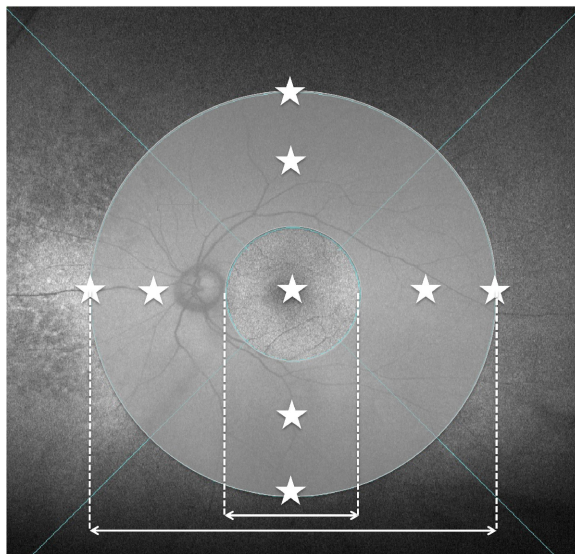

Figure 1 Nine measurement points of choroidal thickness and the area between the 3-papilla diameter and 9-papilla diameter circles (midperipheral area) in which abnormal autofluorescence abnormalities were investigated.

Notes: The nine measurement points of choroidal thickness are indicated by stars. The short double-headed arrow indicates 3-papilla diameter and the long one indicates 9-papilla diameter.

Choroidal vascular hyperpermeability

Similar to previous reports,^{8–10,12} CVH was defined as the presence within the choroid of multifocal areas of hyperfluorescence with blurred margins identified in the late phase of ICGA. For patients with a history of treatments such as photodynamic therapy (PDT) or IVR injections, ICGA images that had been recorded before and after the treatments were reviewed, and changes in CVH were investigated.

Statistical analysis

Statistical analysis was performed using JMP® software version 10.0 (SAS Institute Inc., Cary, NC, USA). Categorical data were assessed using the chi-squared test, and continuous variables were compared using Student's *t*-test. A *P*-value <0.05 was considered significant. Multiple regression analysis was used to examine the associations between

outcomes (ie, choroidal thickness and the proportion of FAF abnormalities) and baseline characteristic factors such as age, axial length, history of IVR injections or PDT, and the presence or absence of CVH.

Results

Patient characteristics

A total of 48 eyes in 48 subjects were assessed, and patient characteristics are summarized in Table 1. Sex, age, and axial length did not differ significantly between patients with and without CVH. None of the patients had retinal angiomatous proliferation. The proportion of PCV patients was higher in the CVH-positive (CVH[+]) AMD eyes. Eight patients had a history of CSC, but the proportion of those with such history did not differ between the two groups (Table 1). Patients comprised seven treatment-naïve patients, ten patients with a history of PDT, and 40 patients with a history of IVR (Table S1). None of the patients had a history of intravitreal aflibercept. Forty-one patients had a history of either PDT or IVR injections. Among 23 patients whose ICGA images before and after treatment were available, no changes in CVH were seen after treatment. For the remaining 18 patients, ICGA images were only available from before the treatment.

Choroidal thickness

The mean choroidal thickness was greater in the CVH(+) AMD eyes than in the CVH-negative (CVH[–]) AMD eyes at the fovea ($325 \pm 78 \mu\text{m}$ versus $229 \pm 108 \mu\text{m}$, respectively; $P=0.0010$, *t*-test), superior point ($277 \pm 62 \mu\text{m}$ versus $215 \pm 58 \mu\text{m}$, respectively; $P=0.0021$, *t*-test), inferior point ($225 \pm 52 \mu\text{m}$ versus $161 \pm 45 \mu\text{m}$, respectively; $P=0.0002$, *t*-test), and nasal point ($202 \pm 57 \mu\text{m}$ versus $165 \pm 59 \mu\text{m}$, respectively; $P=0.042$, *t*-test) (Figure 2A). The choroid was thicker in eyes with PCV than in those with tAMD only at the fovea ($290 \pm 106 \mu\text{m}$ versus $225 \pm 101 \mu\text{m}$, respectively; $P=0.037$, *t*-test) and at the inferior point ($203 \pm 53 \mu\text{m}$ versus $158 \pm 51 \mu\text{m}$, respectively; $P=0.0054$, *t*-test) (Figure 2B).

Table 1 Patient demographics

	CVH(–) AMD	CVH(+) AMD	<i>P</i> -value
n	31	17	
Male, n (%)	15 (48)	12 (71)	0.22*
Age, years (mean ± SD)	74.8±8.1	73.7±6.6	0.60**
History of CSC, n (%)	5 (16)	3 (18)	1.00*
Proportion of PCV, n (%)	13 (42)	15 (88)	0.0022*
Axial length, mm (mean ± SD)	23.3±1.0	23.2±0.7	0.58**

Notes: *Chi-square test; **Student's *t*-test.

Abbreviations: CVH(–), choroidal vascular hyperpermeability-negative; AMD, age-related macular degeneration; CVH(+), choroidal vascular hyperpermeability-positive; n, number; SD, standard deviation; CSC, central serous chorioretinopathy; PCV, polypoidal choroidal vasculopathy.

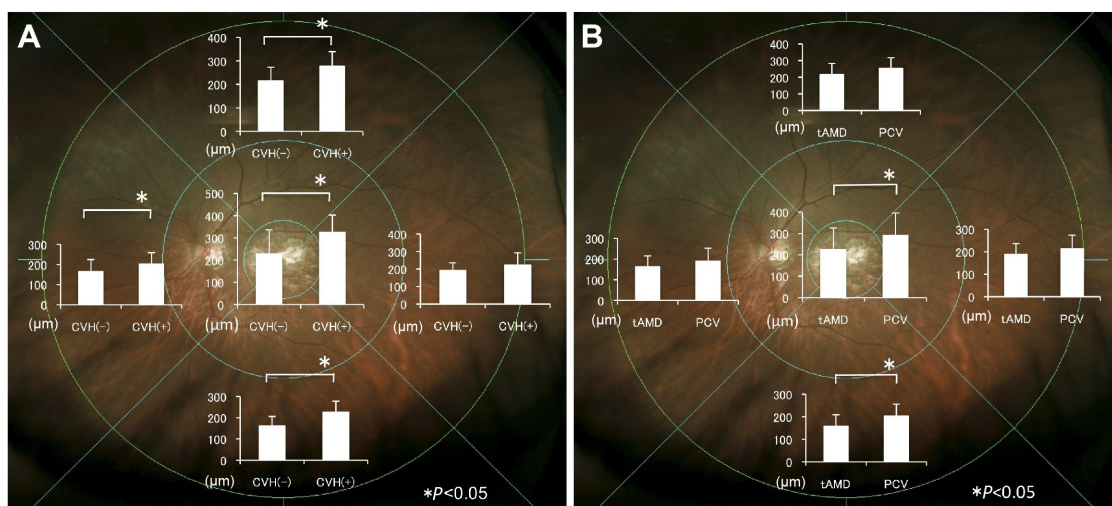

Figure 2 Comparison of choroidal thickness.

Notes: (A) The mean choroidal thickness was higher in CVH(+) AMD eyes than in CVH(-) AMD eyes at the fovea and the superior, inferior, and nasal points. (B) Choroidal thickening was greater in eyes with PCV than in eyes with tAMD at the fovea and inferior point. Asterisks indicate significant differences ($P<0.05$, t-test). Bars indicate SD.

Abbreviations: CVH(-), choroidal vascular hyperpermeability-negative; CVH(+), choroidal vascular hyperpermeability-positive; tAMD, typical age-related macular degeneration; PCV, polypoidal choroidal vasculopathy; AMD, age-related macular degeneration; SD, standard deviation.

Because the subjects were heterogeneous, we performed multiple regression analysis to assess the association between CVH and baseline characteristics such as age, axial length, and history of PDT and/or IVR. This analysis also showed that the presence of CVH was significantly associated with a thicker choroid at the fovea ($P=0.0015$), superior point ($P=0.0029$), inferior point ($P<0.0001$), and nasal point ($P=0.039$), independent of age, axial length, and history of PDT or IVR.

Fundus autofluorescence abnormalities

FAF abnormalities in the midperipheral fundus was observed in 48% (15/31) of the CVH(-) AMD eyes and 82% (14/17) of the CVH(+) AMD eyes ($P=0.031$, chi-squared test) (Figure 3). Among the 29 eyes presenting with FAF abnormalities, increased granular FAF, decreased mottled FAF, and decreased nummular FAF were observed in nine eyes, two eyes, and 18 eyes, respectively.¹⁶ No gravitational tracts were detected in any eyes. Multiple regression showed that

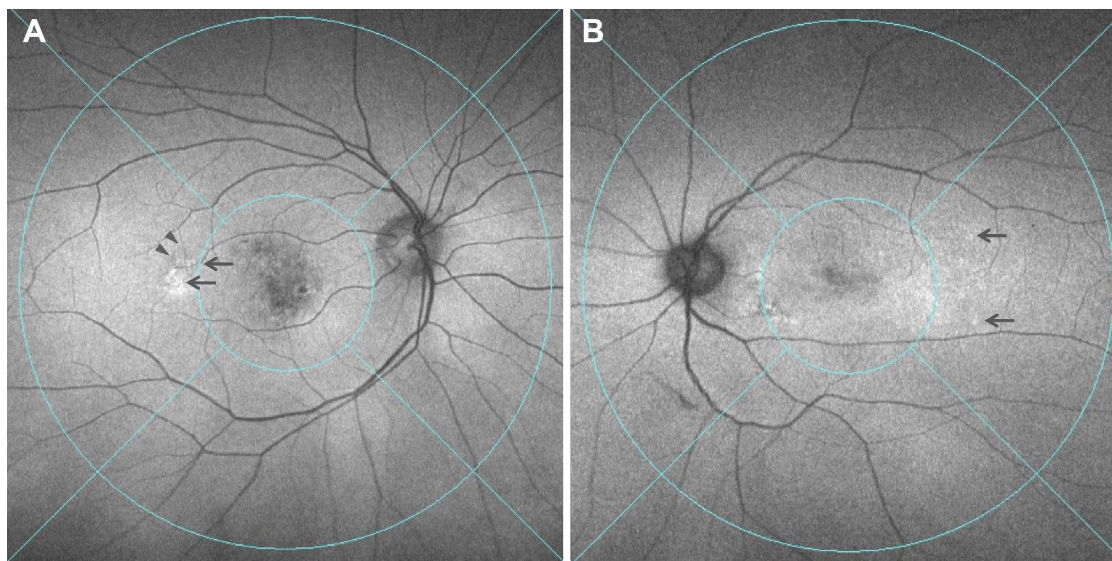

Figure 3 Two representative cases of CVH(+) AMD showing FAF abnormalities in the midperipheral fundus.

Notes: (A) Arrows show hyperfluorescence and arrowheads show hypofluorescence in the temporal midperipheral fundus. (B) Arrows show hyperfluorescence in the temporal midperipheral fundus.

Abbreviations: CVH(+), choroidal vascular hyperpermeability-positive; AMD, age-related macular degeneration; FAF, fundus autofluorescence.

the presence of CVH was significantly associated with the presence of FAF abnormalities ($P=0.025$), independent of age, axial length, and history of PDT or IVR. When AMD was divided into tAMD and PCV, the proportions of FAF abnormalities were 39%, 62%, 100%, and 80% in the CVH(−) tAMD, CVH(−) PCV, CVH(+) tAMD, and CVH(+) PCV eyes, respectively, with no significant differences in the rate of FAF abnormalities between the CVH(+) tAMD and CVH(+) PCV eyes.

Discussion

Choroidal thickness in eyes with exudative AMD and CVH

In this study, the choroid was thicker in the CVH(+) AMD eyes not only at the fovea, but also across a wide area of the fundus. To the best of our knowledge, previous studies have only evaluated choroidal thickness at areas close to the fovea in eyes with exudative AMD.^{8,9,17–19} In the present study, the choroid was thicker in the PCV eyes than in the tAMD eyes at the fovea, similar to the findings of previous studies.^{17–19} However, the difference in choroidal thickness across a wide area of the choroid was even more apparent between the CVH(+) AMD and CVH(−) AMD eyes. Taken together with previous findings,^{8,9,12} our findings support the classification of AMD based on the presence of CVH and suggest that CVH(+) AMD is associated with widespread choroidal thickening.

Recently, ultrawide field ICGA revealed extensive dilated choroidal vessels in the early phase of CSC and areas of choroidal hyperpermeability in the late phase.²⁰ Dilation of choroidal vessels extended along the entire course of the vessel back to the vortex vein ampullas, indicating outflow congestion of the draining vortex vein. Additionally, the area with dilated veins corresponded to the areas of hyperpermeability, even outside the macular area. This indicated that the choroid is affected across a wider area than previously thought, and it is likely to be thick across an extensive area in CSC.

Indeed, in the present study, an extensively thick choroid was observed in CVH(+) AMD patients. Although a history of CSC was not confirmed in many of our subjects, we speculate that a similar mechanism, such as outflow congestion, may be involved in AMD with CVH. There was no significant difference in the choroidal thickness at the temporal point. Because there are few draining choroidal vessels in the temporal choroid,²¹ this finding may further support the theory that congestion of choroidal vessels is the cause of choroidal thickening. The choroidal vessel layer consists of loose connective tissue embedded with numerous

large- and medium-sized blood vessels, and the hydrostatic pressure rise due to congestion may diffuse throughout the choroidal layers to the choriocapillaris, where the main leakage occurs.

Midperipheral FAF abnormalities in exudative AMD eyes with CVH

Recently, ultrawide field imaging of eyes with exudative AMD has frequently revealed abnormalities in peripheral FAF,¹⁶ suggesting that attention should be paid not only to the clinical findings of the macular area, but also to the peripheral RPE and overlying neurosensory retina when investigating exudative AMD. In the present study, we also frequently noted peripheral FAF abnormalities in AMD eyes with CVH, regardless of the presence of tAMD or PCV. FAF abnormalities are caused by differences in the levels of lipofuscin in the RPE cells.^{22–24} Lipofuscin contains toxic compounds such as A2E (N-retinylidene-N-retinylethanolamine), and excessive lipofuscin accumulation, which causes increased FAF,^{22,23} represents a common pathway in various degenerative and monogenetic retinal diseases.^{23,25,26} The causes of reduced FAF signaling include reduced RPE lipofuscin density and increased RPE melanin content.²⁴ The loss of the RPE also leads to decreased lipofuscin density, making regions hypofluorescent.^{23,24} Thus, almost all FAF abnormalities represent various degrees of RPE alteration. In the present study, AMD with CVH was frequently accompanied by both alterations in peripheral RPE and widespread changes in choroidal thickness.

Recently, a new clinical entity termed pachychoroid pigment epitheliopathy was reported.²⁷ Patients with pachychoroid pigment epitheliopathy show choroidal thickening and a spectrum of overlying RPE abnormalities around the fovea. This entity was documented as a forme fruste of CSC, but none of the reported 18 eyes had clinically detectable macular edema, subretinal fluid, pigmental epithelium detachment, or CNV during the follow-up period. Given that our CVH(+) AMD patients showed choroidal and RPE changes similar to patients with pachychoroid pigment epitheliopathy in the peripheral fundus, we surmise that pachychoroid pigment epitheliopathy also occurs in the peripheral fundus at least in a subset of CVH(+) AMD cases.

Limitations

There are several limitations in the present study. First, it had a retrospective design and was not based on a pre-established protocol such as that used for ICGA. In our study, ICGA was limited to the posterior 50°, and correspondence between

choroidal thickness and hyperpermeability could not be fully identified. Second, all patients were from a single institution and the number of subjects was moderately small. Third, the patients were heterogeneous, including treatment-naïve patients and patients with a history of PDT or multiple IVR injections. It has been reported that subfoveal choroidal thickness decreases by approximately 20 μm by 12 months after IVR in AMD²⁸ and decreases by about 40 μm by 6 months after PDT in PCV.²⁹ However, in the present study, the proportion of the subjects who had a history of PDT or IVR was lower in the CVH(–) group. Even if the treatment had affected choroidal thickness, the choroid before treatment would have been thinner in the CVH(–) group than in the CVH(+) group. Additionally, multiple regression analysis showed that CVH was associated with choroidal thickening and a higher frequency of FAF abnormalities, independent of a history of PDT or IVR treatment. Lastly, no difference was seen in a history of CSC between CVH(+) AMD and CVH(–) AMD patients, which contradicts our previous finding; however, this could be due to recall bias or to the relatively small sample size of the present study.

Conclusion

This study demonstrated that AMD with CVH is characterized by a broadly thickened choroid and is frequently associated with peripheral FAF abnormalities. The majority of CVH(+) AMD patients in this study did not have a history of CSC or clinical findings suggesting a history of CSC (ie, gravitational tract), leading us to conclude that the terminology “CNV secondary to CVH” rather than “CNV secondary to CSC”³⁰ is more appropriate for describing AMD with CVH, because CNV secondary to CSC constitutes only a subset of CNV secondary to CVH. AMD with CVH presents with broad changes to the RPE and choroid, and may have distinguishing clinical characteristics.

Acknowledgment

This study was supported in part by a grant-in-aid from the Ministry of Education, Culture, Sports, Science and Technology of Japan.

Disclosure

The authors report no conflicts of interest in this work.

References

- Piccolino FC, Borgia L. Central serous chorioretinopathy and indocyanine green angiography. *Retina*. 1994;14(3):231–242.
- Prünte C, Flammer J. Choroidal capillary and venous congestion in central serous chorioretinopathy. *Am J Ophthalmol*. 1996;121(1):26–34.
- Spaide RF, Campeas L, Haas A, et al. Central serous chorioretinopathy in younger and older adults. *Ophthalmology*. 1996;103(12):2070–2079; discussion 2079–2080.
- Lafaut BA, Salati C, Priem H, De Laey JJ. Indocyanine green angiography is of value for the diagnosis of chronic central serous chorioretinopathy in elderly patients. *Graefes Arch Clin Exp Ophthalmol*. 1998;236(7):513–521.
- Tsujikawa A, Ojima Y, Yamashiro K, et al. Punctate hyperfluorescent spots associated with central serous chorioretinopathy as seen on indocyanine green angiography. *Retina*. 2010;30(5):801–809.
- Spaide RF, Yannuzzi LA, Slakter JS, Sorenson J, Orlach DA. Indocyanine green videoangiography of idiopathic polypoidal choroidal vasculopathy. *Retina*. 1995;15(2):100–110.
- Sasahara M, Tsujikawa A, Musashi K, et al. Polypoidal choroidal vasculopathy with choroidal vascular hyperpermeability. *Am J Ophthalmol*. 2006;142(4):601–607.
- Jirattanasopa P, Ooto S, Nakata I, et al. Choroidal thickness, vascular hyperpermeability, and complement factor H in age-related macular degeneration and polypoidal choroidal vasculopathy. *Invest Ophthalmol Vis Sci*. 2012;53(7):3663–3672.
- Koizumi H, Yamagishi T, Yamazaki T, Kinoshita S. Relationship between clinical characteristics of polypoidal choroidal vasculopathy and choroidal vascular hyperpermeability. *Am J Ophthalmol*. 2013;155(2):305–313.e1.
- Cho HJ, Kim HS, Jang YS, et al. Effects of choroidal vascular hyperpermeability on anti-vascular endothelial growth factor treatment for polypoidal choroidal vasculopathy. *Am J Ophthalmol*. 2013;156(6):1192–1200.e1.
- Gass JD. Biomicroscopic and histopathologic considerations regarding the feasibility of surgical excision of subfoveal neovascular membranes. *Am J Ophthalmol*. 1994;118(3):285–298.
- Miyake M, Tsujikawa A, Yamashiro K, et al. Choroidal neovascularization in eyes with choroidal vascular hyperpermeability. *Invest Ophthalmol Vis Sci*. 2014;55(5):3223–3230.
- Maruko I, Iida T, Saito M, Nagayama D, Saito K. Clinical characteristics of exudative age-related macular degeneration in Japanese patients. *Am J Ophthalmol*. 2007;144(1):15–22.
- Obata R, Yanagi Y, Kami J, Takahashi H, Inoue Y, Tamaki Y. Polypoidal choroidal vasculopathy and retinohoroidal anastomosis in Japanese patients eligible for photodynamic therapy for exudative age-related macular degeneration. *Jpn J Ophthalmol*. 2006;50(4):354–360.
- Sho K, Takahashi K, Yamada H, et al. Polypoidal choroidal vasculopathy: incidence, demographic features, and clinical characteristics. *Arch Ophthalmol*. 2003;121(10):1392–1396.
- Tan CS, Heussen F, Sadda SR. Peripheral autofluorescence and clinical findings in neovascular and non-neovascular age-related macular degeneration. *Ophthalmology*. 2013;120(6):1271–1277.
- Chung SE, Kang SW, Lee JH, Kim YT. Choroidal thickness in polypoidal choroidal vasculopathy and exudative age-related macular degeneration. *Ophthalmology*. 2011;118(5):840–845.
- Koizumi H, Yamagishi T, Yamazaki T, Kawasaki R, Kinoshita S. Subfoveal choroidal thickness in typical age-related macular degeneration and polypoidal choroidal vasculopathy. *Graefes Arch Clin Exp Ophthalmol*. 2011;249(8):1123–1128.
- Rishi P, Rishi E, Mathur G, Raval V. Ocular perfusion pressure and choroidal thickness in eyes with polypoidal choroidal vasculopathy, wet-age-related macular degeneration, and normals. *Eye (Lond)*. 2013;27(9):1038–1043.
- Pang CE, Shah VP, Sarraf D, Freund KB. Ultra-widefield imaging with autofluorescence and indocyanine green angiography in central serous chorioretinopathy. *Am J Ophthalmol*. 2014;158(2):362–371.e2.
- Mori K, Gehlbach PL, Yoneya S, Shimizu K. Asymmetry of choroidal venous vascular patterns in the human eye. *Ophthalmology*. 2004;111(3):507–512.
- Delori FC, Dorey CK, Staurengi G, Arend O, Goger DG, Weiter JJ. In vivo fluorescence of the ocular fundus exhibits retinal pigment epithelium lipofuscin characteristics. *Invest Ophthalmol Vis Sci*. 1995;36(3):718–729.

23. Holz FG, Bindewald-Wittich A, Fleckenstein M, Dreyhaupt J, Scholl HP, Schmitz-Valckenberg S; FAM-Study Group. Progression of geographic atrophy and impact of fundus autofluorescence patterns in age-related macular degeneration. *Am J Ophthalmol*. 2007;143(3):463–472.
24. Nandakumar N, Buzney S, Weiter JJ. Lipofuscin and the principles of fundus autofluorescence: a review. *Semin Ophthalmol*. 2012;27(5–6):197–201.
25. Boulton M, Dayhaw-Barker P. The role of the retinal pigment epithelium: topographical variation and ageing changes. *Eye (Lond)*. 2001;15(Pt 3):384–389.
26. Schütt F, Davies S, Kopitz J, Holz FG, Boulton ME. Photodamage to human RPE cells by A2-E, a retinoid component of lipofuscin. *Invest Ophthalmol Vis Sci*. 2000;41(8):2303–2308.
27. Warrow DJ, Hoang QV, Freund KB. Pachychoroid pigment epitheliopathy. *Retina*. 2013;33(8):1659–1672.
28. Yamazaki T, Koizumi H, Yamagishi T, Kinoshita S. Subfoveal choroidal thickness after ranibizumab therapy for neovascular age-related macular degeneration: 12-month results. *Ophthalmol*. 2012;119(8):1621–1627.
29. Maruko I, Iida T, Sugano Y, Saito M, Sekiryu T. Subfoveal retinal and choroidal thickness after verteporfin photodynamic therapy for polypoidal choroidal vasculopathy. *Am J Ophthalmol*. 2011;151(4):594–603.e1.
30. Fung AT, Yannuzzi LA, Freund KB. Type 1 (sub-retinal pigment epithelial) neovascularization in central serous chorioretinopathy masquerading as neovascular age-related macular degeneration. *Retina*. 2012;32(9):1829–1837.

Supplementary material

Table S1 Previous treatments of patients

	CVH(–) AMD	CVH(+) AMD	P-value
Patients, n	31	17	
Treatment naïve, n (%)	5 (16)	2 (12)	1
PDT, n (%)	5 (16)	5 (29)	0.29
Mean number of PDT treatments	1.2	1.4	0.55
IVR, n (%)	25 (81)	15 (88)	0.69
Mean number of IVR treatments	4.3	4.7	0.68

Abbreviations: CVH(–), choroidal vascular hyperpermeability-negative; AMD, age-related macular degeneration; CVH(+), choroidal vascular hyperpermeability-positive; n, number; PDT, photodynamic therapy; IVR, intravitreal ranibizumab.

Clinical Ophthalmology

Dovepress

Publish your work in this journal

Clinical Ophthalmology is an international, peer-reviewed journal covering all subspecialties within ophthalmology. Key topics include: Optometry; Visual science; Pharmacology and drug therapy in eye diseases; Basic Sciences; Primary and Secondary eye care; Patient Safety and Quality of Care Improvements. This journal is indexed on

Submit your manuscript here: <http://www.dovepress.com/clinical-ophthalmology-journal>

PubMed Central and CAS, and is the official journal of The Society of Clinical Ophthalmology (SCO). The manuscript management system is completely online and includes a very quick and fair peer-review system, which is all easy to use. Visit <http://www.dovepress.com/testimonials.php> to read real quotes from published authors.